Orvosi képző eljárások

Pelvis

Férfi medence, axialis CT felvétel / 1.



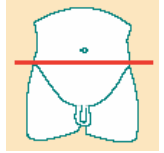

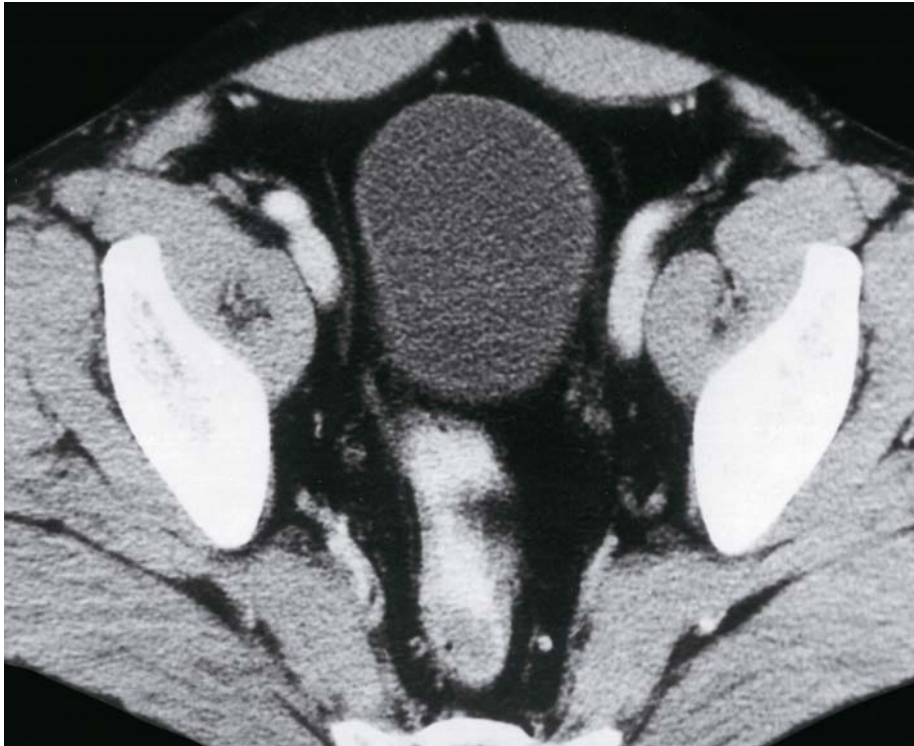

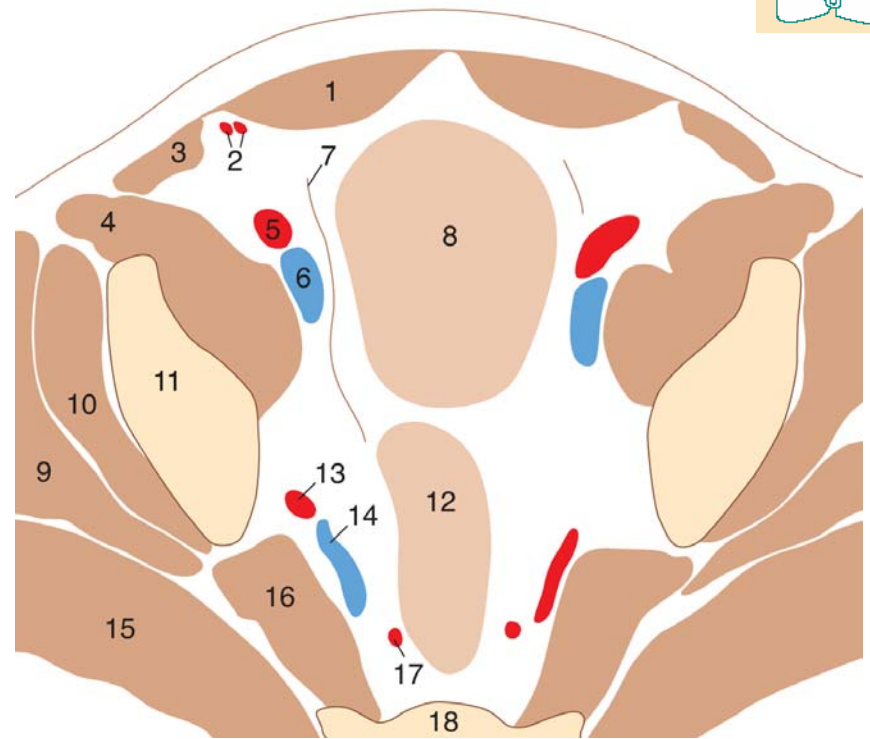

1. M. rectus abdominis
2. A et v. epigastrica inf.
3. M. obliquus internus
4. M. iliopsoas
5. A. iliaca ext.
6. V. iliaca ext.
7. Vas deferens
8. Vesica urinaria
9. M. gluteus med.

10. M. gluteus min.
11. Os ilium
12. Rectum
13. A. iliaca int.
14. V. iliaca int.
15. M. gluteus max.
16. M. piriformis
17. A. rectalis sup.
18. Sacrum

Férfi medence, axialis CT felvétel / 2.



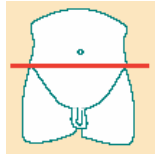

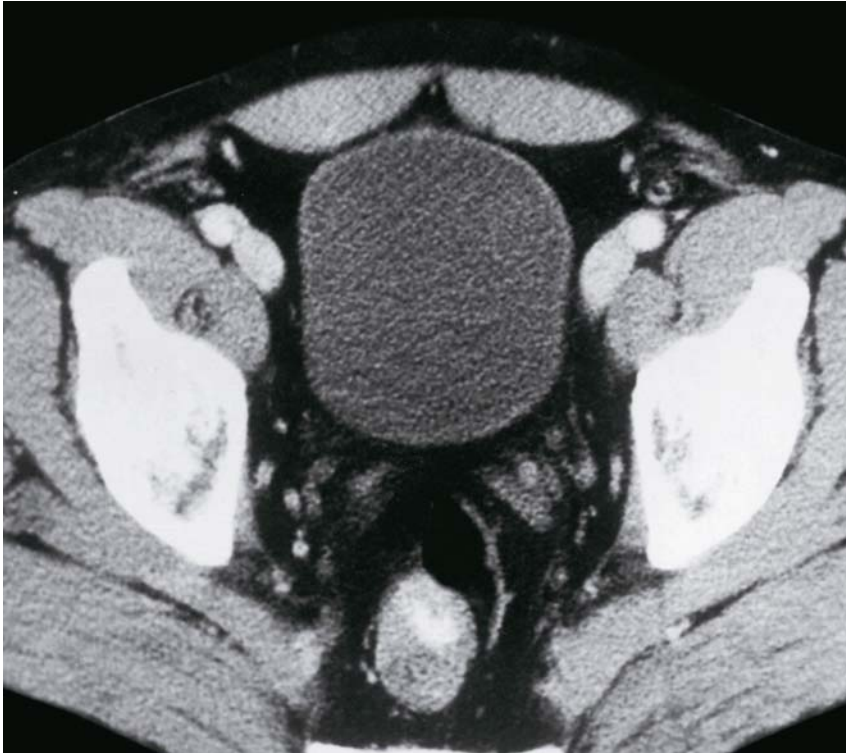

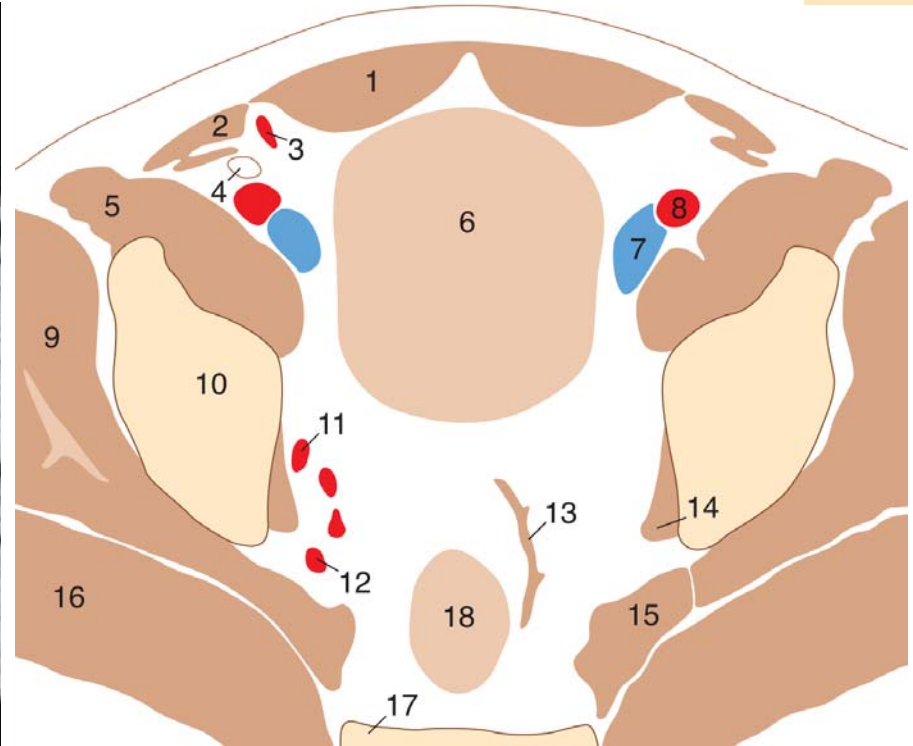

1. M. rectus abdominis
2. Canalis inguinalis (anulus inguinalis prof.)
3. A. et v. epigastrica inf.
4. Ductus deferens
5. M. iliopsoas
6. Vesica urinaria
7. V. iliaca ext.
8. A. iliaca ext.
9. Mm. glutei med. et minim.

10. Os ilium
11. A. obturatoria
12. A. glutea ág
13. Perirectalis kötőszöveti hurok
14. M. obturator int.
15. M. piriformis
16. M. gluteus max.
17. Sacrum
18. Rectum

Férfi medence, axialis CT felvétel / 3.



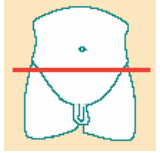

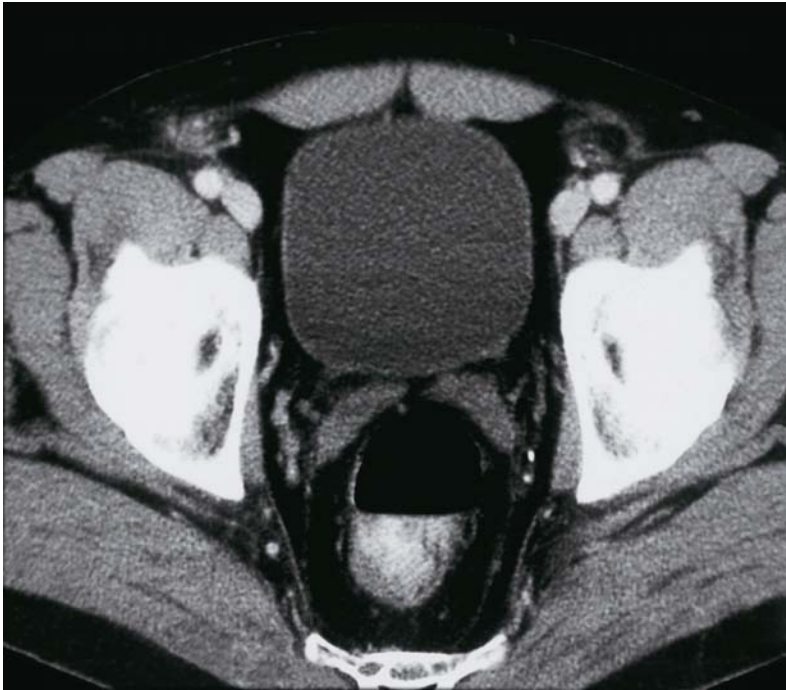

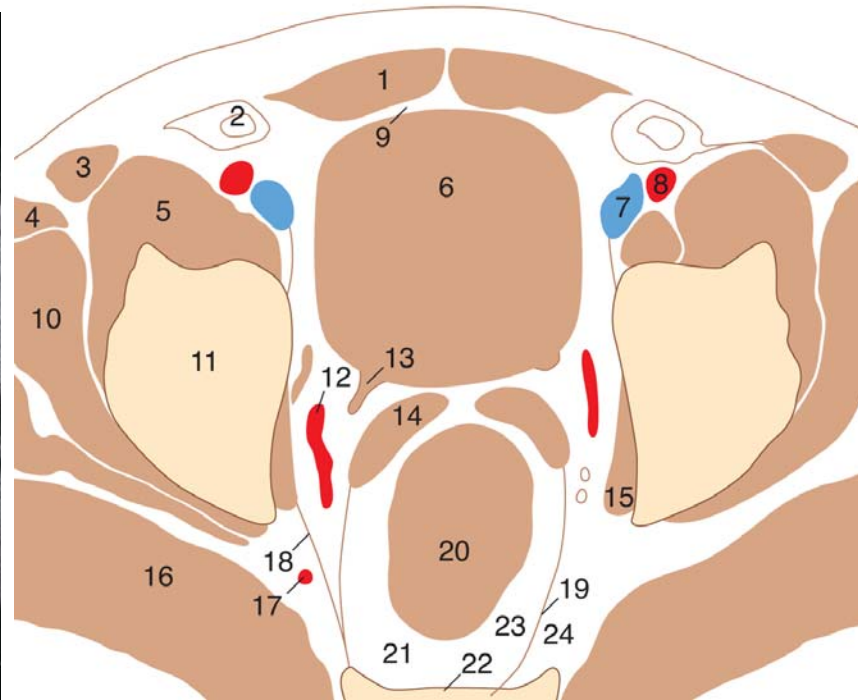

1. M. rectus abdominis
2. Canalis inguinalis et funiculus spermaticus
3. M. sartorius
4. M. gluteus minim.
5. M. iliopsoas
6. Vesica urinaria
7. V. femoralis
8. A. femoralis
9. Spatium prevesicale (Retzius)
10. M. gluteus med.
11. Acetabulum
12. A. iliaca int.

13. Ostium ureteris
14. Vesicula seminalis
15. M. obturator int.
16. M. gluteus max.
17. A. glutea inf.
18. M. levator ani
19. Perirectalis kötőszövetes hurok
20. Rectum
21. Spatium retrorectale
22. Sacrum
23. Perirectalis zsírszövet
24. Pararectalis zsírszövet

Férfi medence, axialis CT felvétel / 4.



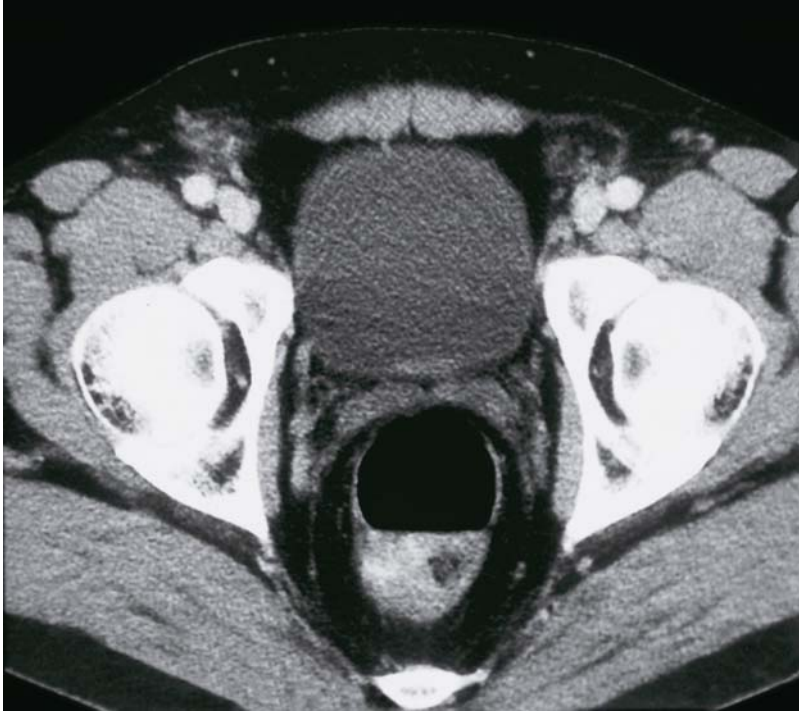

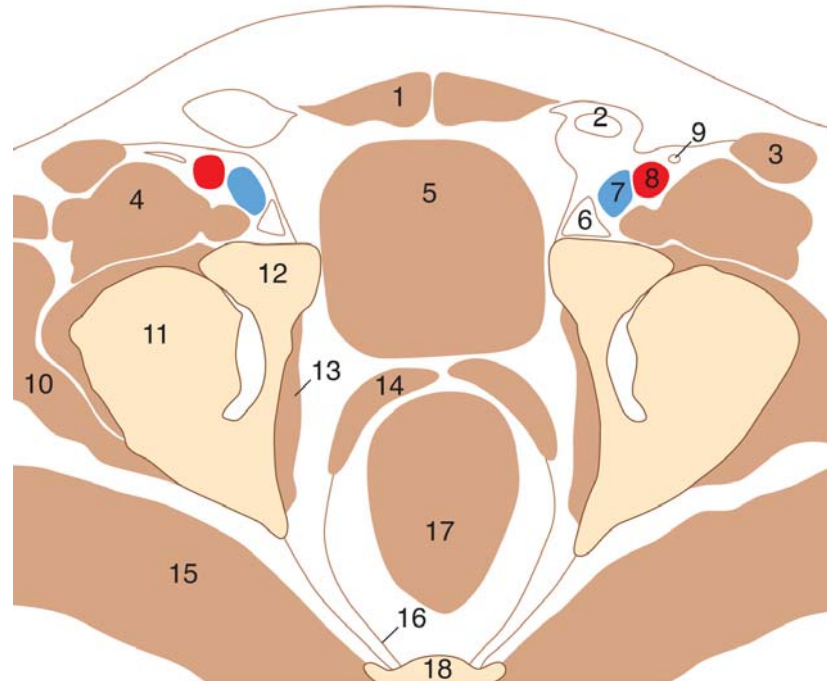

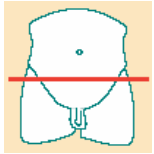

1. M. rectus abdominis
2. Canalis inguinalis et funiculus spermaticus
3. M. sartorius
4. M. iliopsoas
5. Vesica urinaria
6. Canalis femoralis (septum femorale, lacuna lymph.)
7. V. femoralis
8. A. femoralis
9. N. femoralis

10. M. gluteus med.
11. Caput femoris
12. Acetabulum (pars pubica)
13. M. obturator int.
14. Vesicula seminalis
15. M. gluteus max.
16. Perirectalis kötőszövetes hurok
17. Rectum
18. Sacrum

Férfi medence, axialis CT felvétel / 5.



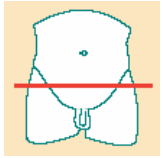

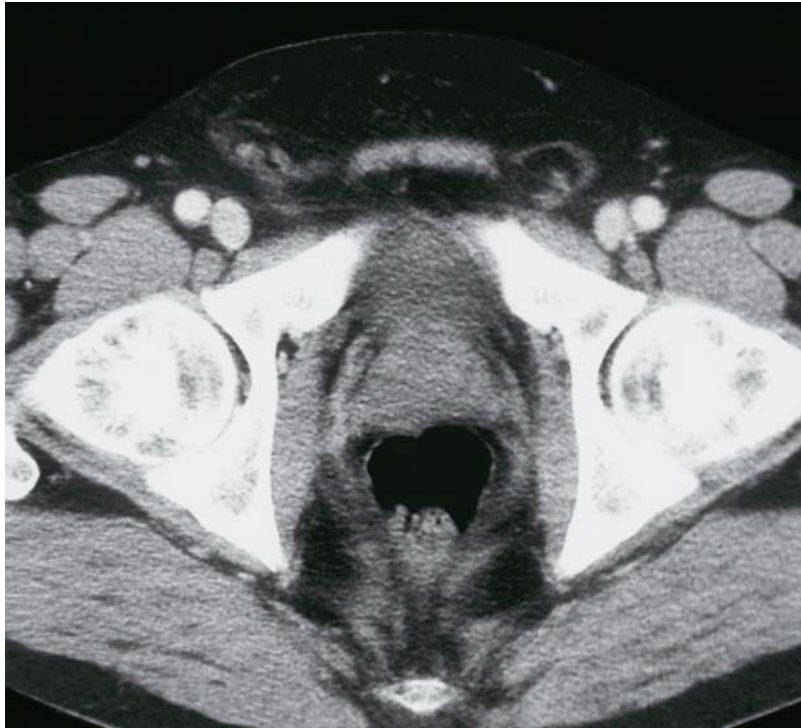

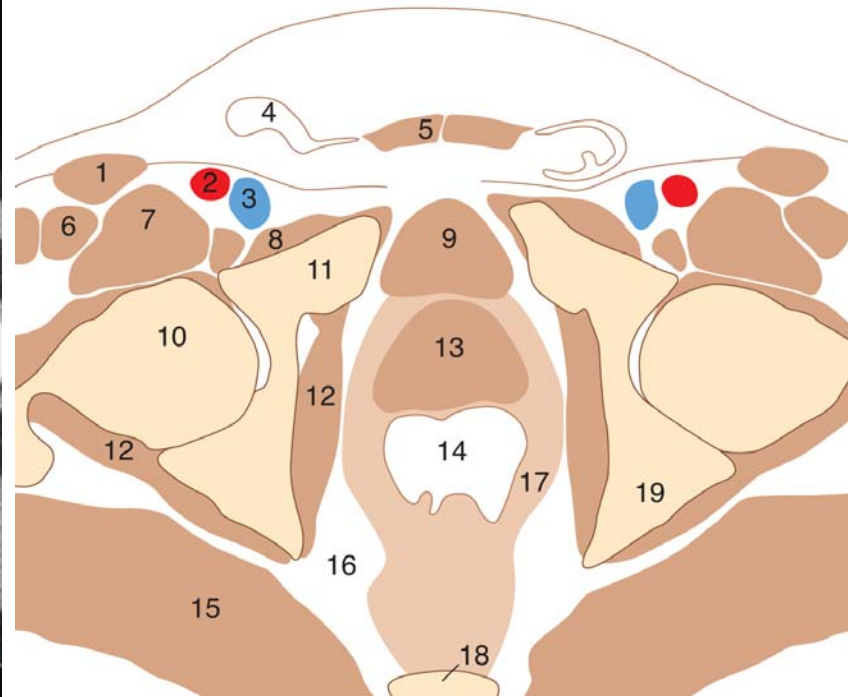

1. M. sartorius
2. A. femoralis
3. V. femoralis
4. Funiculus spermaticus
5. M. rectus abdominis et m. pyramidalis
6. M. rectus femoris
7. M. iliopsoas
8. M. pectineus
9. Vesica urinaria
10. Caput femoris

11. Acetabulum, pars pubica
12. M. obturator int.
13. Prostata
14. Rectum
15. M. gluteus max.
16. Fossa ischioanalis (ischioirectalis)
17. M. levator ani
18. Sacrum
19. Acetabulum, pars ischiadica

Férfi medence, axialis CT felvétel / 6.



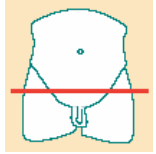

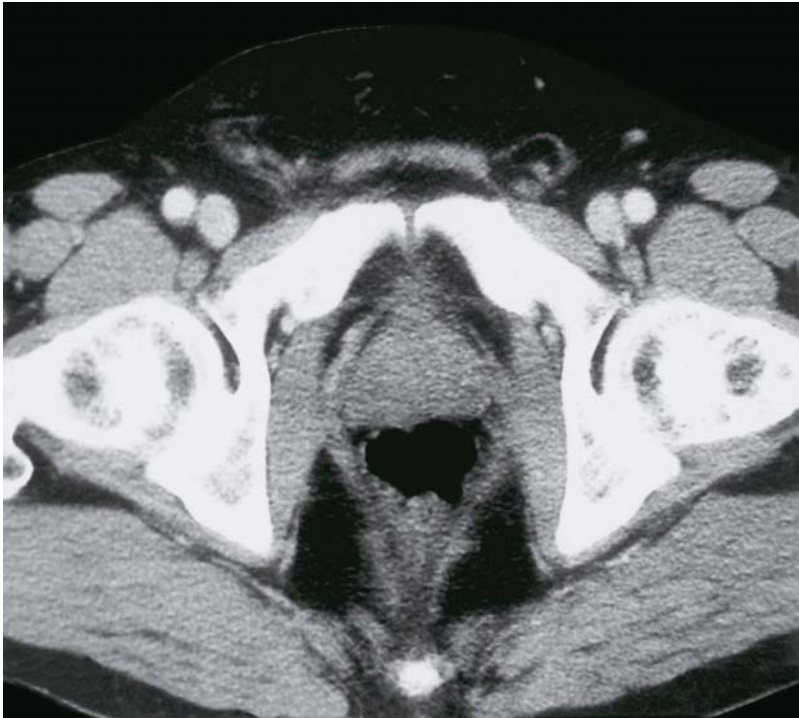

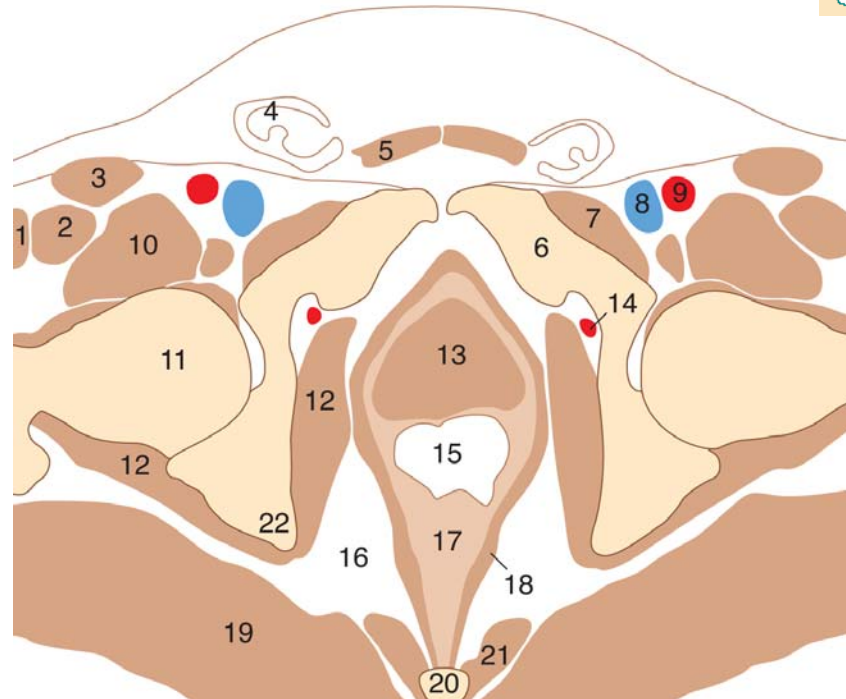

1. M. tensor fasciae latae
2. M. rectus femoris
3. M. sartorius
4. Funiculus spermaticus
5. M. rectus abdominis et m. pyramidalis
6. Os pubis
7. M. pectineus
8. V. femoralis
9. A. femoralis
10. M. iliopsoas
11. Femur

12. M. obturator int.
13. Prostata
14. A. obturatoria
15. Rectum
16. Fossa ischioanalis (ischioirectalis)
17. Spatium retrorectale
18. M. levator ani
19. M. gluteus max.
20. Os coccygis
21. M. coccygeus
22. Spina ischiadica

Férfi medence, axialis CT felvétel / 7.



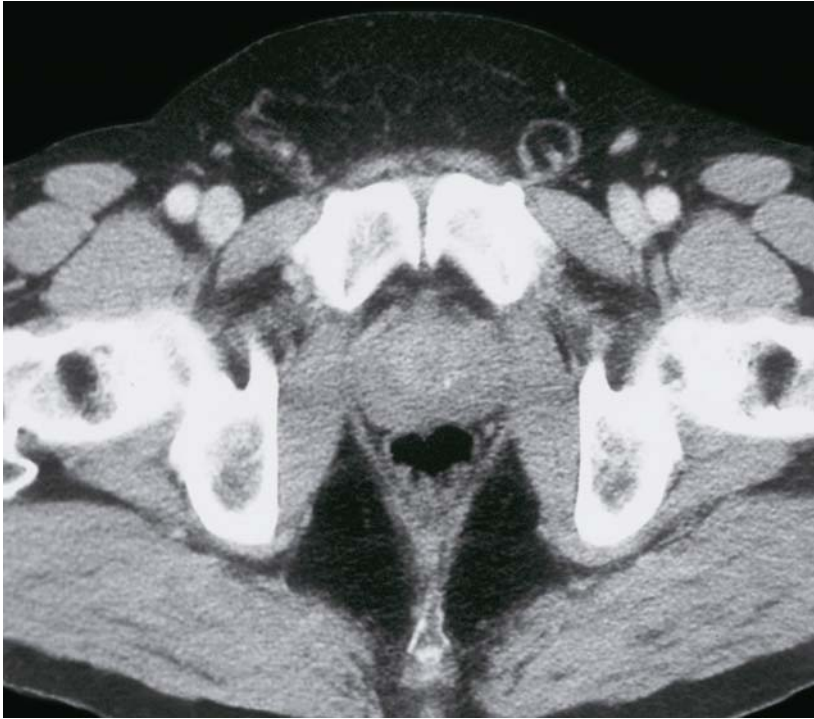

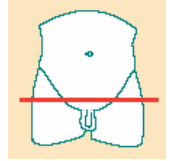

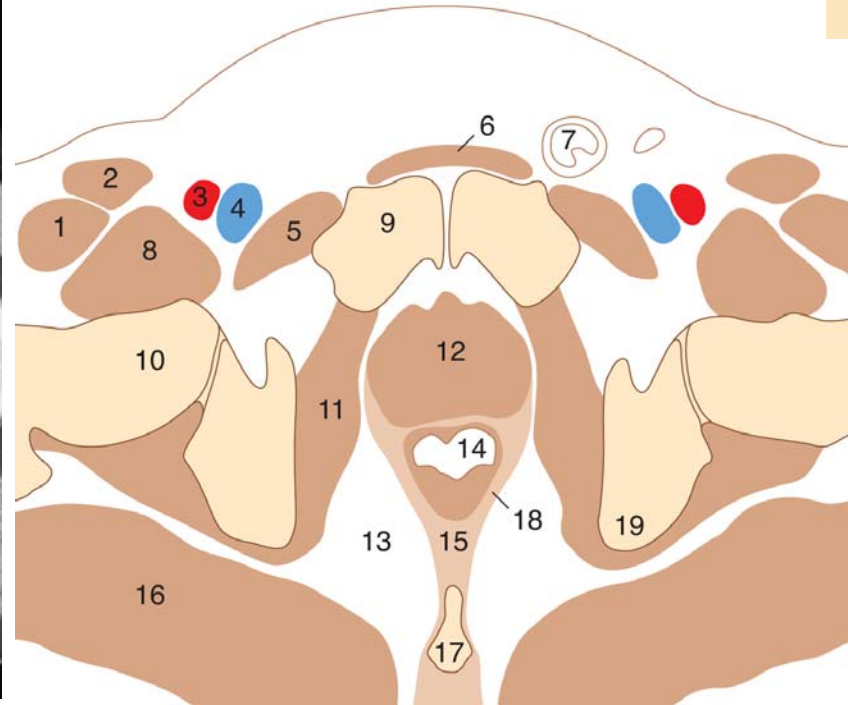

1. M. rectus femoris
2. M. sartorius
3. A. femoralis
4. V. femoralis
5. M. pectineus
6. Insertiones mm. rect. abdom. et pyramidalis
7. Funiculus spermaticus
8. M. iliopsoas
9. Os pubis
10. Femur

11. M. obturator int.
12. Prostata
13. Fossa ischioanalis (ischiorectalis)
14. Rectum
15. Lig. anococcygeum et m. coccygeus
16. M. gluteus max.
17. Os coccygis
18. M. levator ani
19. Tuber ischiadicum

Férfi medence és gát, axialis MRI felvétel / 1 / A



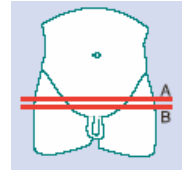

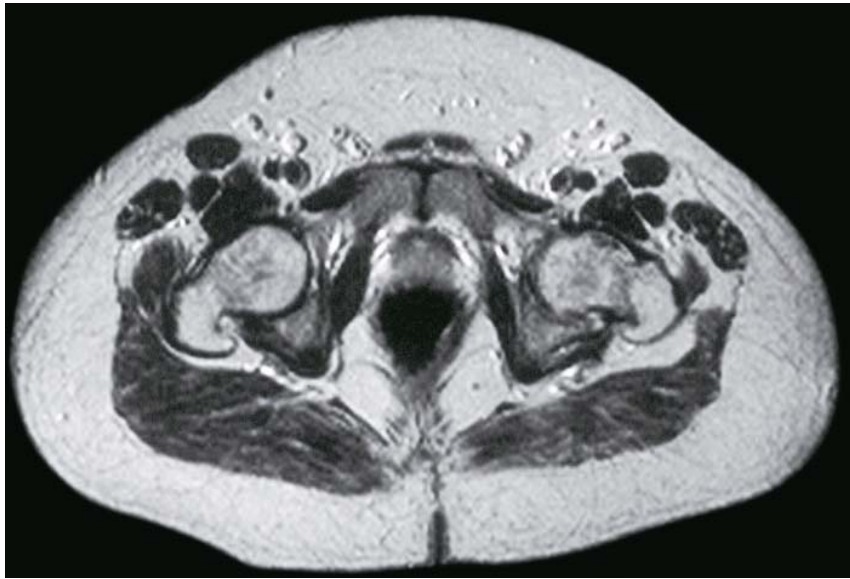

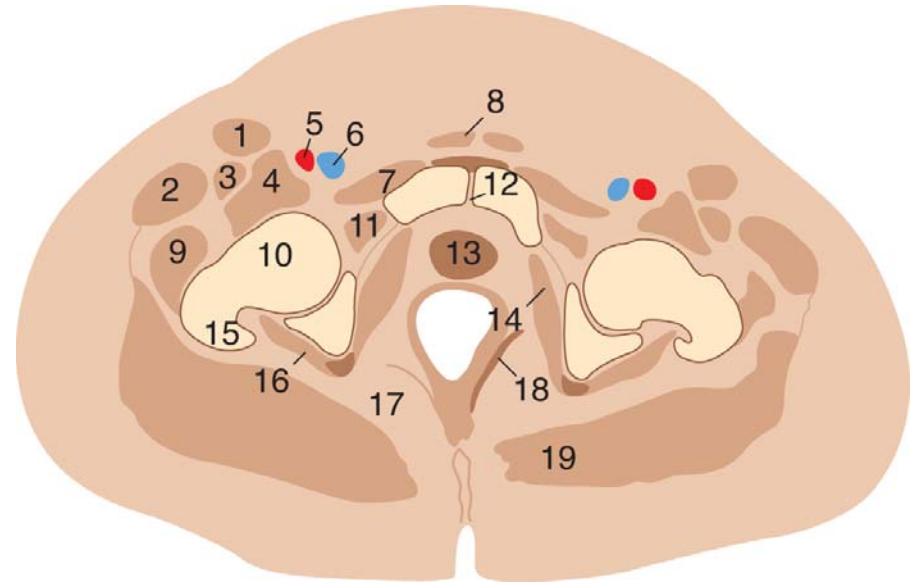

1. M. sartorius
2. M. tensor fasciae latae
3. M. rectus femoris
4. M. iliopsoas
5. A. femoralis
6. V. femoralis
7. M. pectineus
8. M. pyramidalis
9. M. gluteus med.

10. Caput femoris
11. M. obturator ext.
12. Symphysis
13. Prostata et pars prostatica urethrae
14. M. obturator int.
15. Trochanter major
16. M. gemellus sup. et inf.
17. Fossa ischioanalis
18. M. levator ani
19. M. gluteus maximus

Férfi medence és gát, axialis MRI felvétel / 1 / B



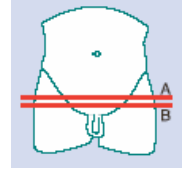

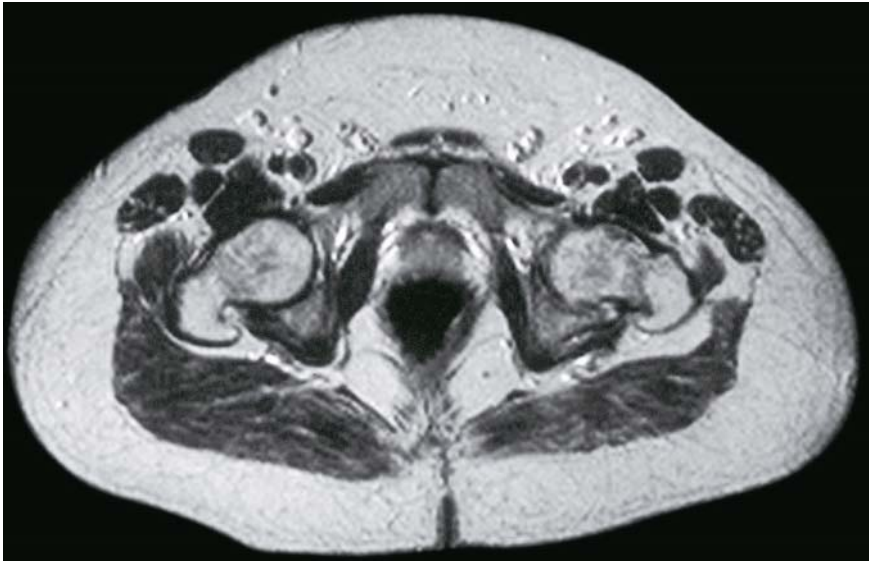

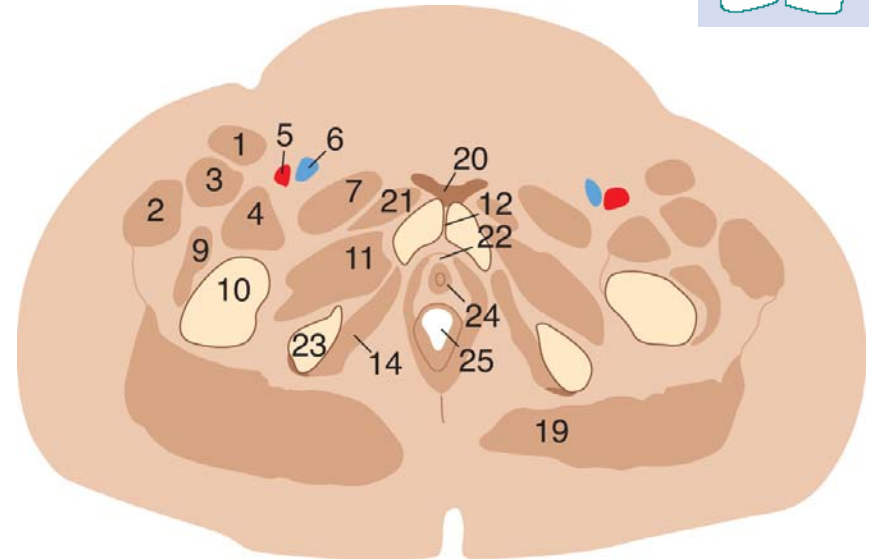

1. M. sartorius
2. M. tensor fasciae latae
3. M. rectus femoris
4. M. iliopsoas
5. A. femoralis
6. V. femoralis
7. M. pectineus
8. M. pyramidalis
9. M. gluteus med.
10. Caput femoris
11. M. obturator ext.
12. Symphysis
13. Prostata et pars prostatica urethrae

14. M. obturator int.
15. Trochanter major
16. M. gemellus sup. et inf.
17. Fossa ischioanalis
18. M. levator ani
19. M. gluteus maximus
20. Lig. sup. pubis
21. M. adductor brevis
22. Diaphragma urogenitale
23. Tuber ischiadicum
24. Urethra, pars membranacea
25. Rectum

Férfi medence és gát, axialis MRI felvétel / 2 / A



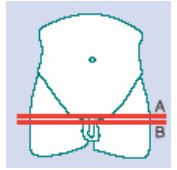

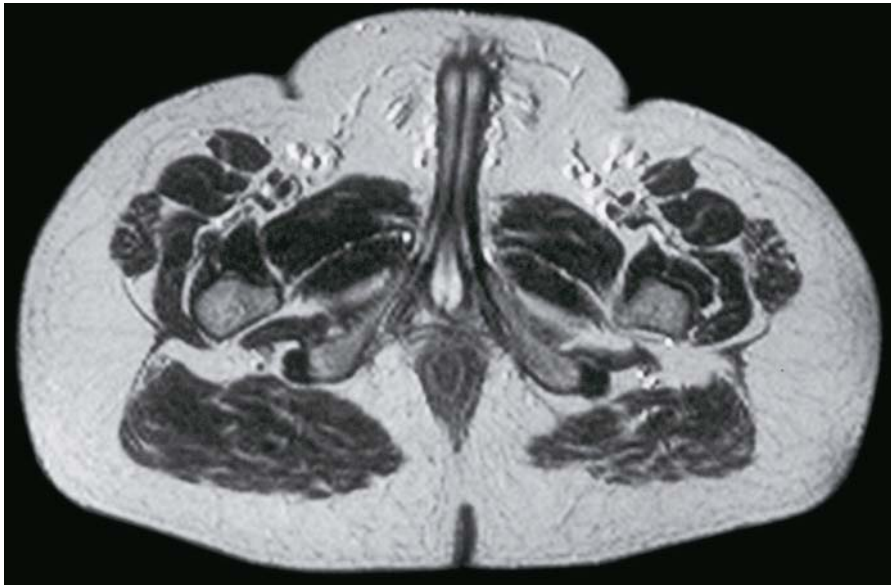

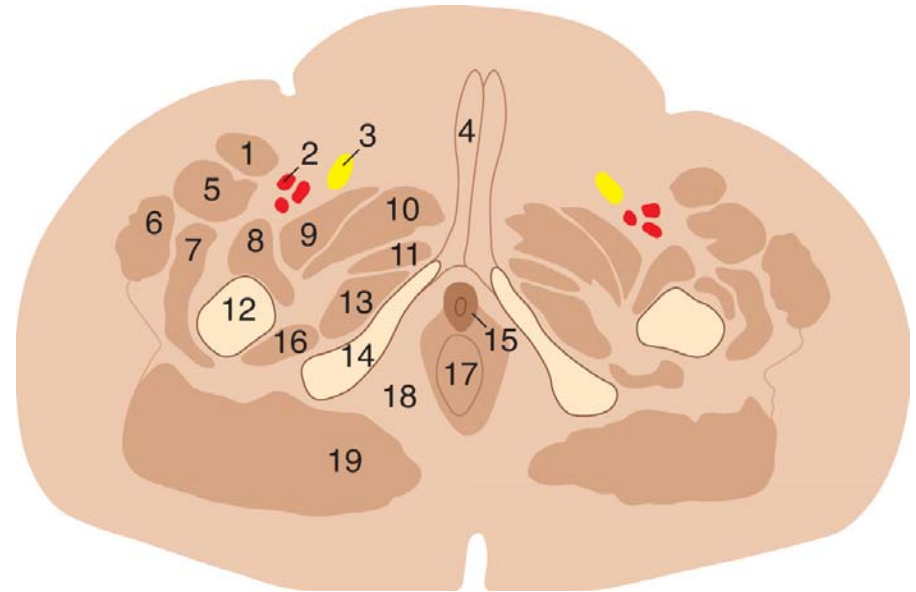

1. M. sartorius
2. A. et v. femoralis
3. Nodus lymphaticus inguin.
4. Corpus cavernosum penis
5. M. rectus femoris
6. M. tensor fasciae latae
7. M. vastus lat.
8. M. vastus intermed.
9. M. pectineus

10. M. adductor brevis
11. M. adductor minimus
12. Femur
13. M. obturator ext.
14. Ramus ossis ischii
15. Bulbus urethrae
16. M. quadratus femoris
17. Rectum
18. Fossa ischioanalis
19. M. gluteus maximus

Férfi medence és gát, axialis MRI felvétel / 2 / B



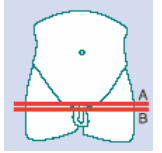

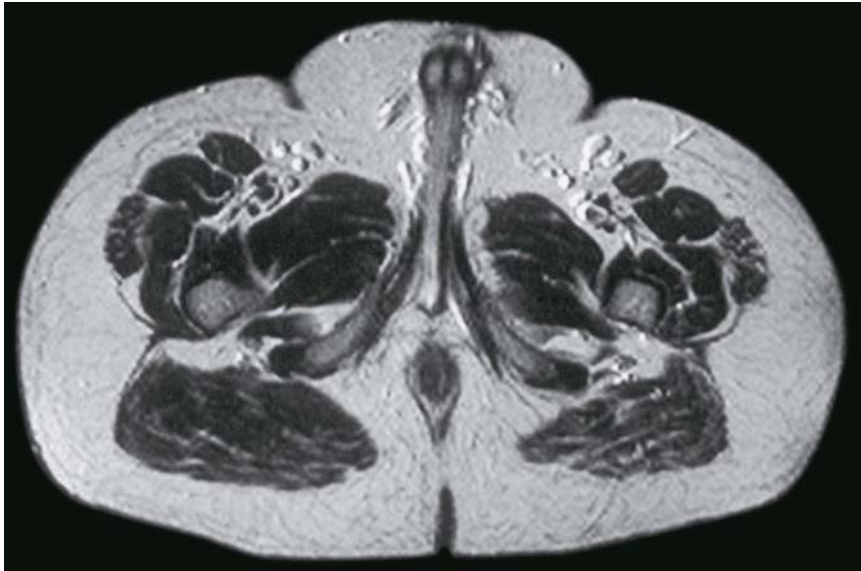

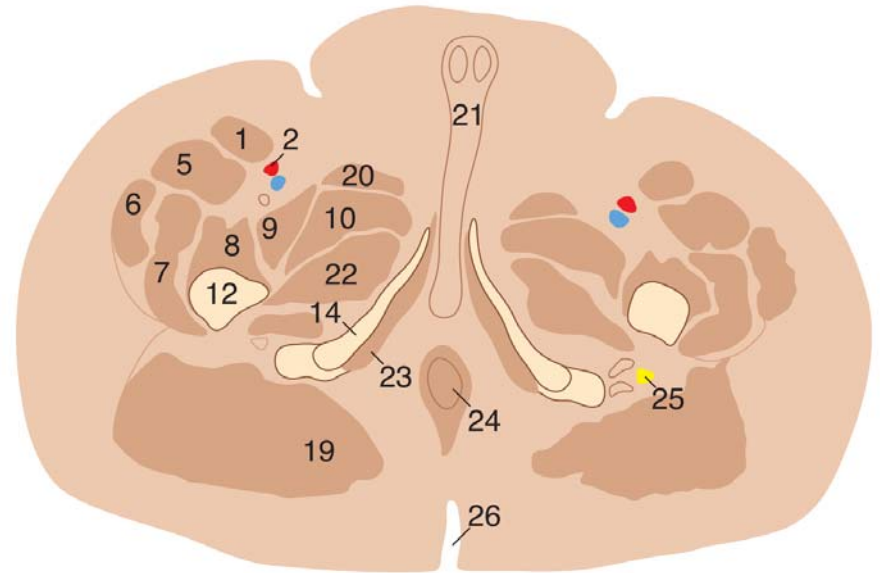

1. M. sartorius
2. A. et v. femoralis
5. M. rectus femoris
6. M. tensor fasciae latae
7. M. vastus lat.
8. M. vastus intermed.
9. M. pectineus
10. M. adductor brevis
11. M. adductor minimus
12. Femur
13. M. obturator ext.
14. Ramus ossis ischii

15. Bulbus urethrae
16. M. quadratus femoris
17. Rectum
18. Fossa ischioanalis
19. M. gluteus maximus
20. M. adductor longus
21. Corpus spongiosum urethrae
22. M. adductor minim. et m. obturator ext.
23. M. ischiocavernosus et crus penis
24. Canalis analis
25. N. ischiadicus
26. Crena ani

Férfi medence sagittalis MRI felvétel / 1.



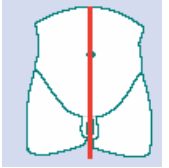

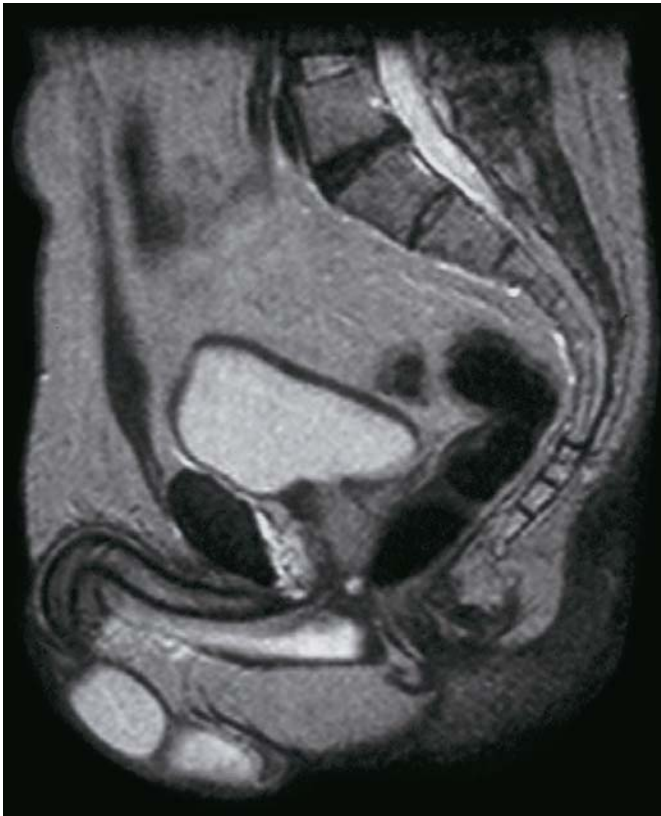

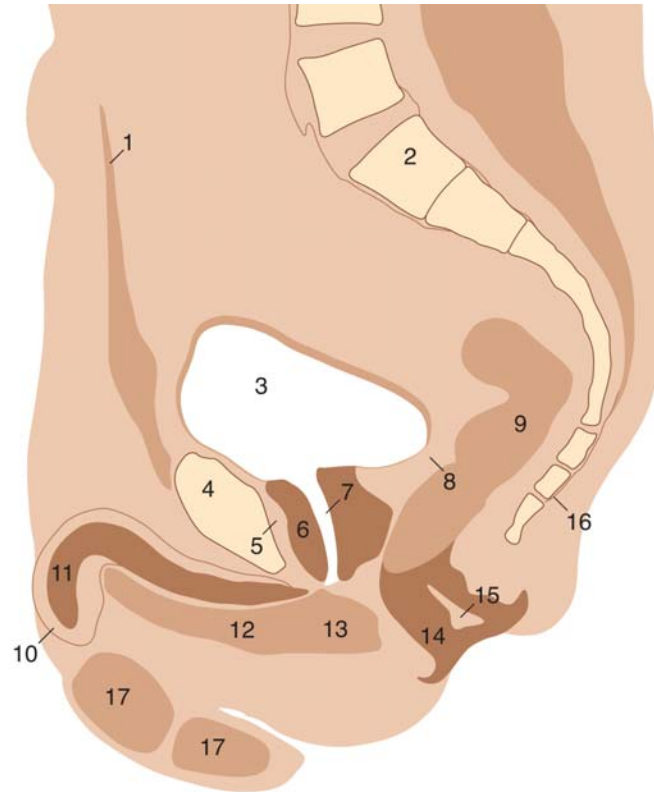

1. M. rectus abdominis
2. Sacrum
3. Vesica urinaria
4. Os pubis
5. Spatium prevesicale (Retzius)
6. Prostata
7. Urethra, pars prostatica
8. Excavatio rectovesicalis
9. Rectum

10. Glans penis
11. Corpus cavernosum
12. Corpus spongiosum
13. Bulbus penis
14. M. sphincter ani ext.
15. Canalis analis
16. Os coccygis
17. Testis

Férfi medence sagittalis MRI felvétel / 2.



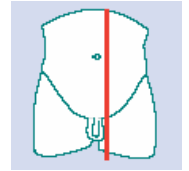

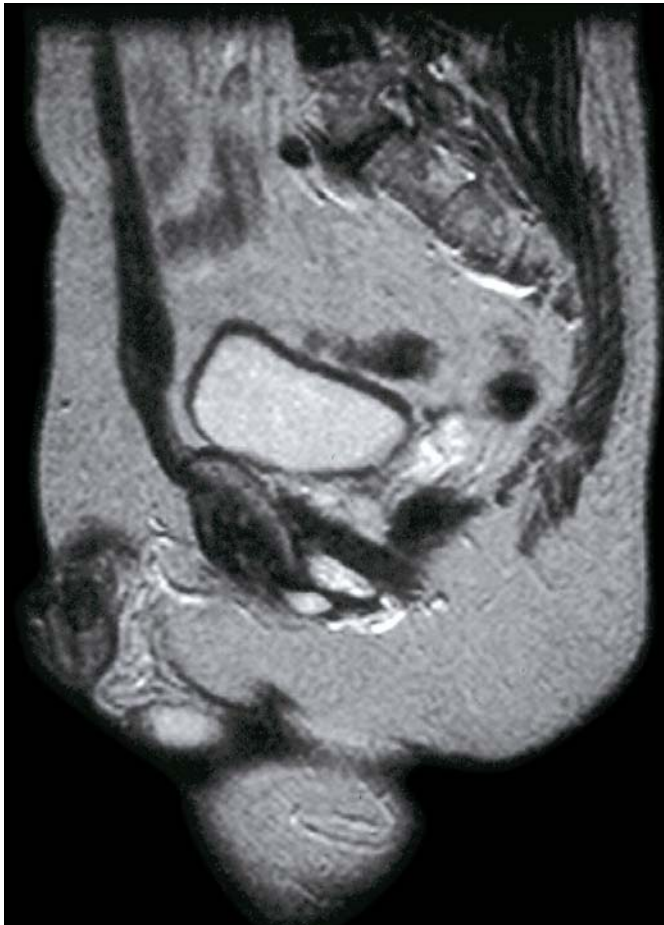

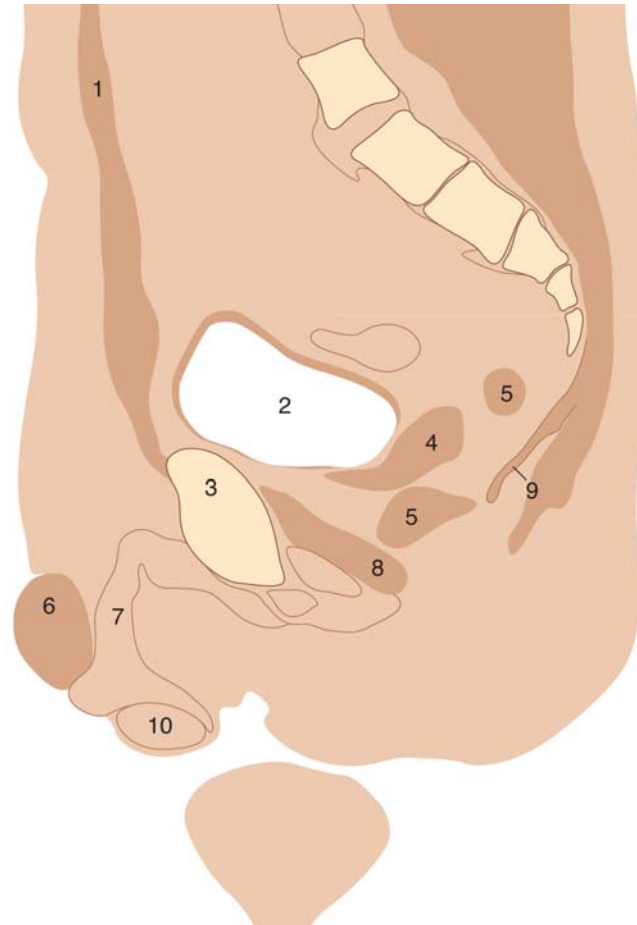

1. M. rectus abdominis
2. Vesica urinaria
3. Os pubis
4. Vesicula seminalis
5. Rectum

6. Glans penis
7. Funiculus spermaticus
8. M. levator prostatae et m. puborectalis
9. Lig. anococcygeum
10. Scrotum

Női medence, axialis CT felvétel / 1.



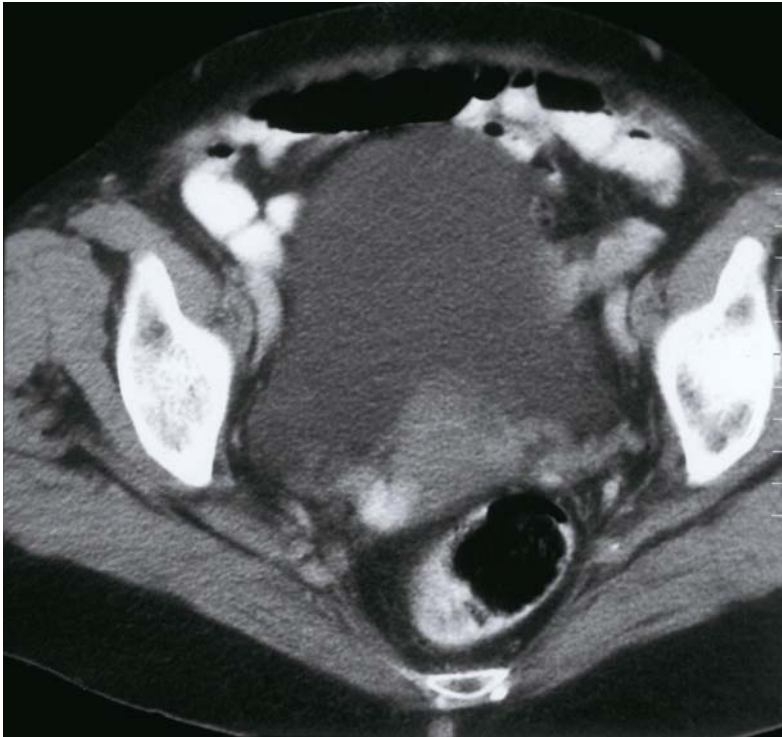

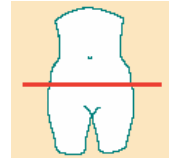

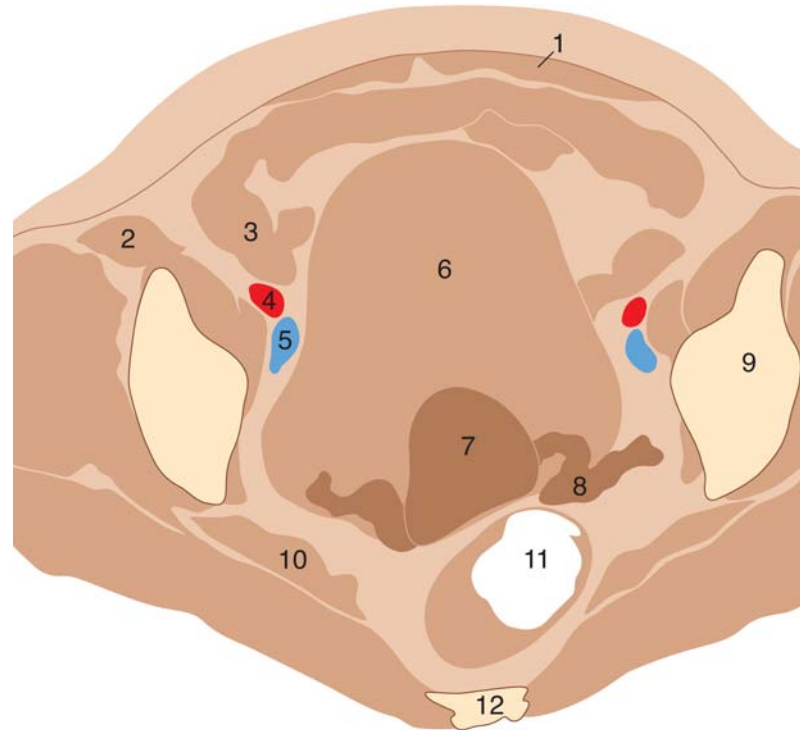

1. M. rectus abdominis
2. M. iliopsoas
3. Ileum
4. A. iliaca ext.
5. V. iliaca ext.
6. Vesica urinaria

7. Corpus uteri
8. Tuba uterina
9. Acetabulum
10. M. piriformis
11. Rectum
12. Sacrum

Női medence, axialis CT felvétel / 2.



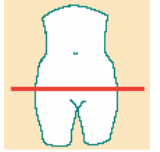

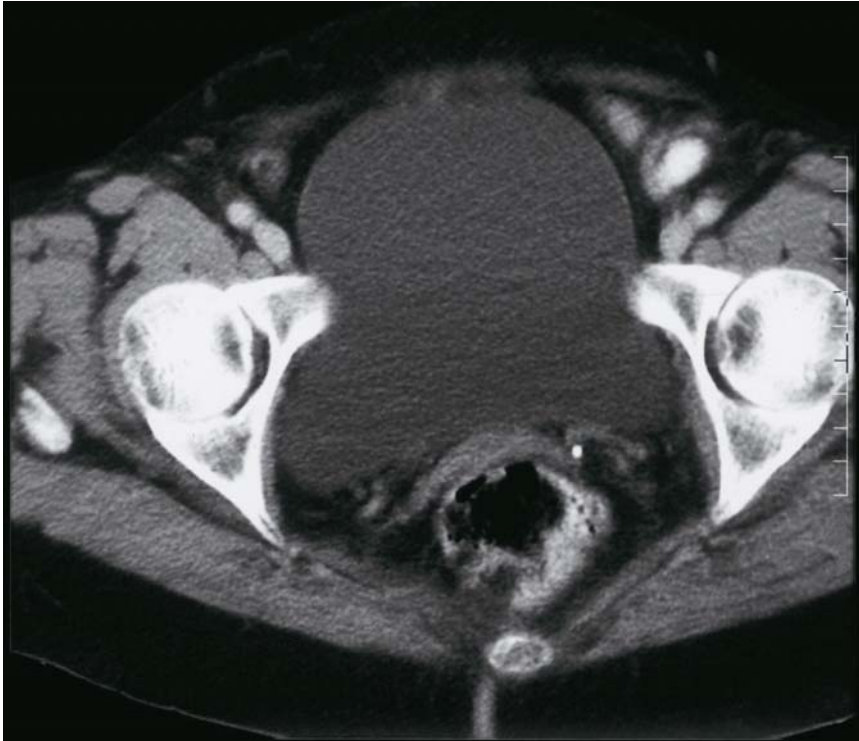

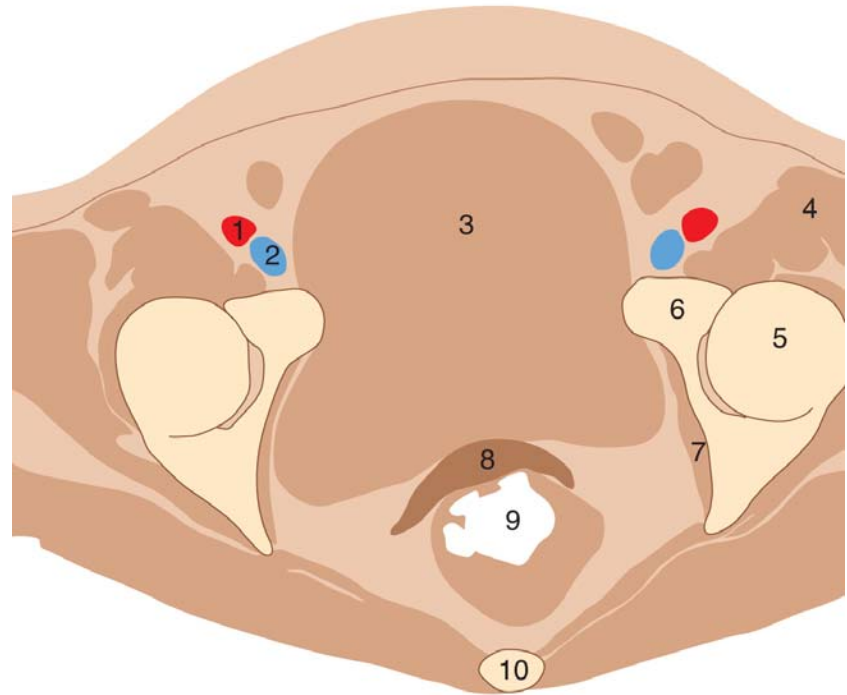

1. A. femoralis
2. V. femoralis
3. Vesica urin.
4. M. iliopsoas
5. Caput femoris

6. Acetabulum
7. M. obturator int.
8. Vagina
9. Rectum
10. Coccyx

Női medence, axialis MRI felvétel / A.



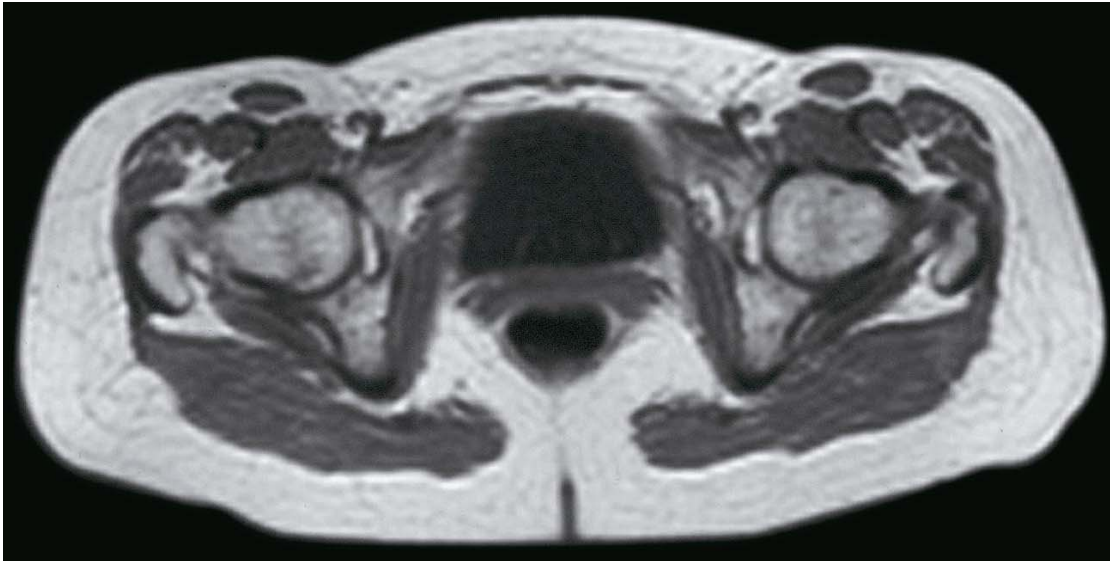

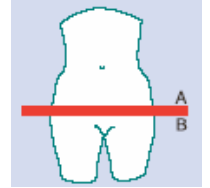

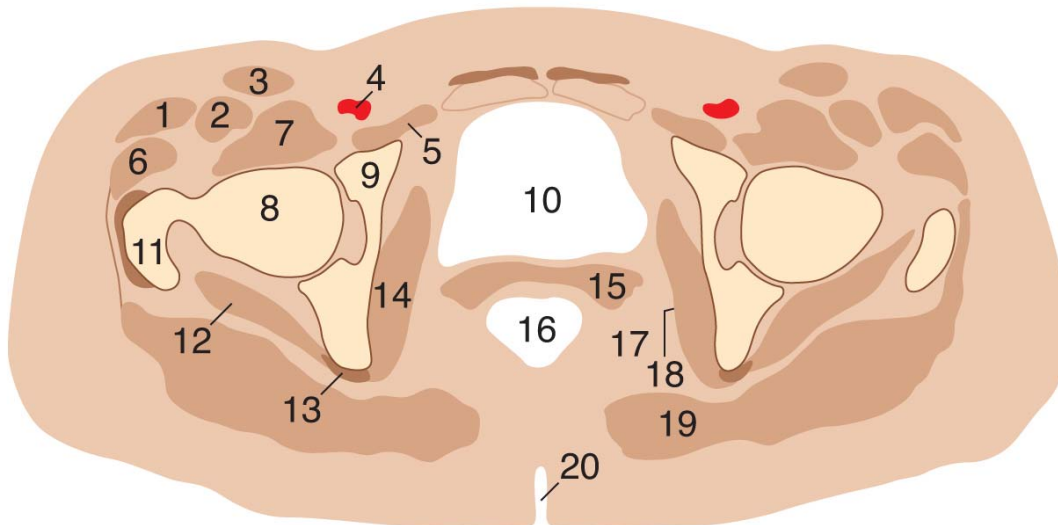

1. M. tensor fasciae latae
2. M. rectus femoris
3. M. sartorius
4. Vasa femoralia
5. M. pectineus
6. M. gluteus med.
7. M. iliopsoas
8. Femur
9. Acetabulum
10. Vesica urin.
11. Trochanter maior
12. Mm. gemelli
13. Tendo m. obtur. int.
14. M. obturator int.
15. Vagina
16. Rectum
17. Fossa ischioanalis
18. Canalis pudendalis
19. M. gluteus max.
20. Crena ani

Női medence, axialis MRI felvétel / B.



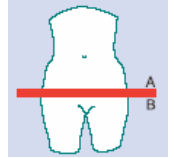

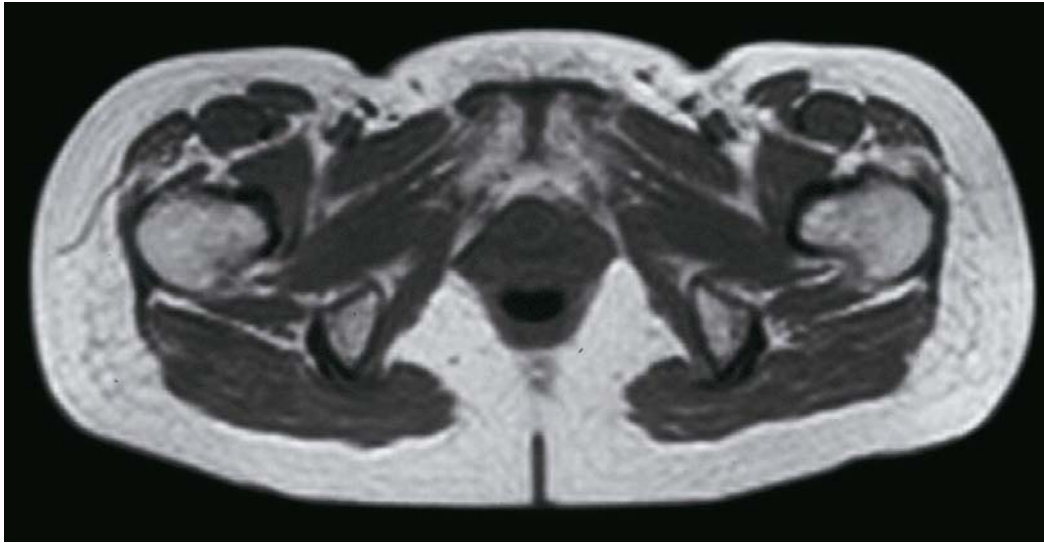

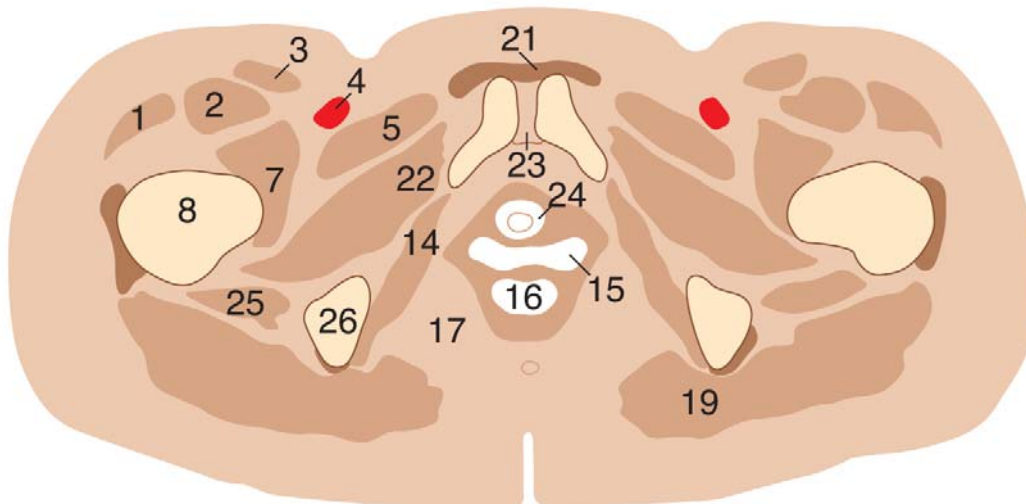

1. M. tensor fasciae latae
2. M. rectus femoris
3. M. sartorius
4. Vasa femoralia
5. M. pectineus
6. M. gluteus medius
7. M. iliopsoas
8. Femur
14. M. obturator int.
15. Vagina
16. Rectum
17. Fossa ischioanalis
19. M. gluteus max.
21. Lig. pubicum sup.
22. M. obturator ext.
23. Symphysis pubis et lig. arcuatum
24. Urethra
25. M. quadratus femoris
26. Tuber ischiadicum

Női medence és gát, axialis MRI felvétel / A.



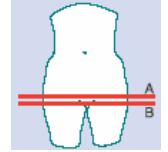

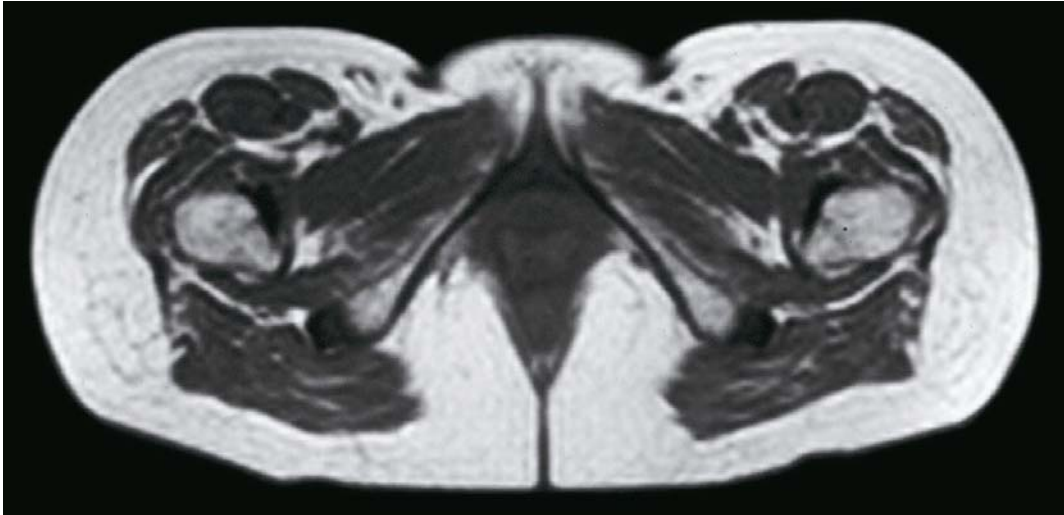

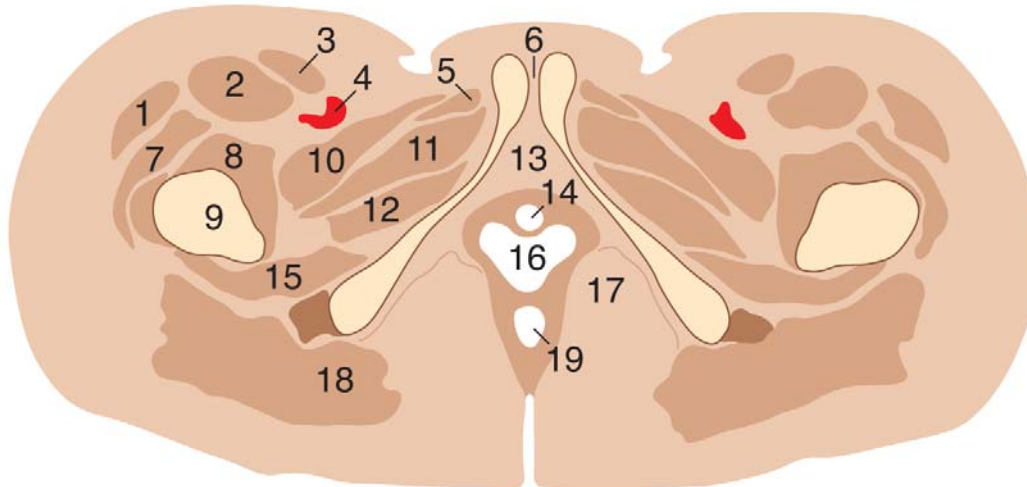

1. M. tensor fasciae latae
2. M. rectus femoris
3. M. sartorius
4. Vasa femoralia
5. M. adductor brevis
6. Symphysis pubis
7. M. vastus lat.
8. M. vastus intermed.
9. Femur
10. M. pectineus
11. M. adductor longus
12. M. obturator ext.
13. Diaphragma urogenitale
14. M. obturator int.
15. M. quadratus femoris
16. Vagina
17. Fossa ischioanalis
18. M. gluteus max.
19. Rectum
20. Labia majora
21. M. adductor magnus
22. Vestibulum vaginae

Női medence és gát, axialis MRI felvétel / B.



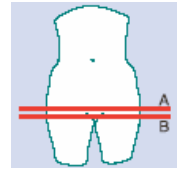

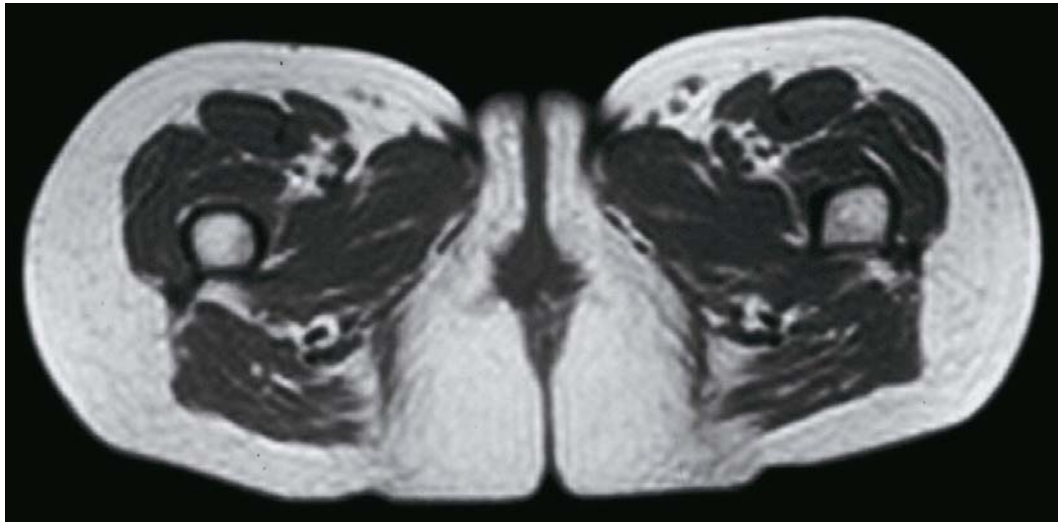

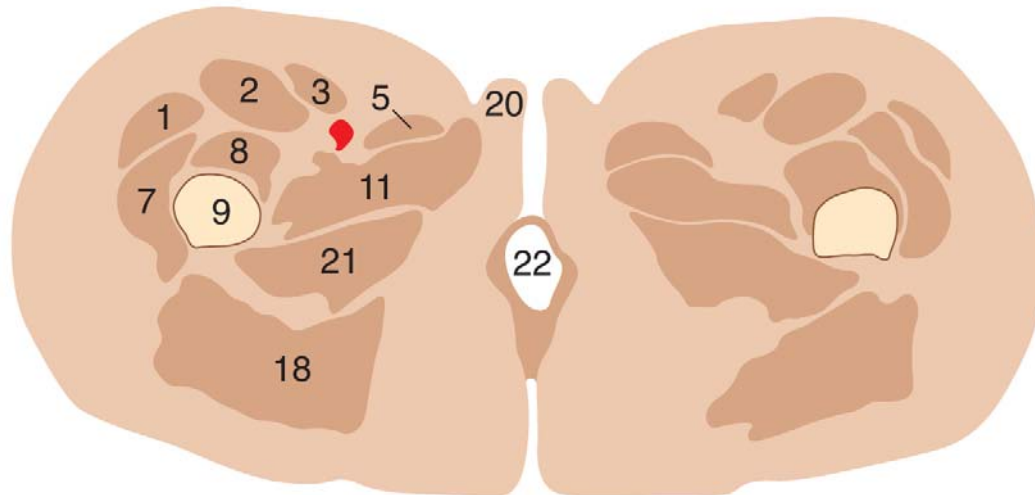

1. M. tensor fasciae latae
2. M. rectus femoris
3. M. sartorius
4. Vasa femoralia
5. M. adductor brevis
6. Symphysis pubis
7. M. vastus lat.
8. M. vastus intermed.
9. Femur
10. M. pectineus
11. M. adductor longus
12. M. obturator ext.
13. Diaphragma urogenitale
14. M. obturator int.
15. M. quadratus femoris
16. Vagina
17. Fossa ischioanalis
18. M. gluteus max.
19. Rectum
20. Labia majora
21. M. adductor magnus
22. Vestibulum vaginae

Női medence és gát, sagittalis MRI felvétel



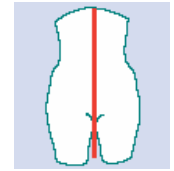

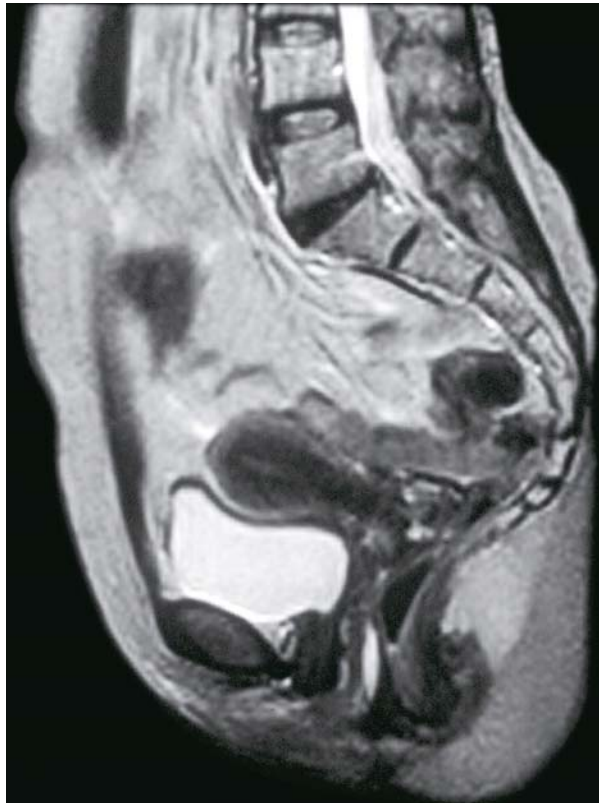

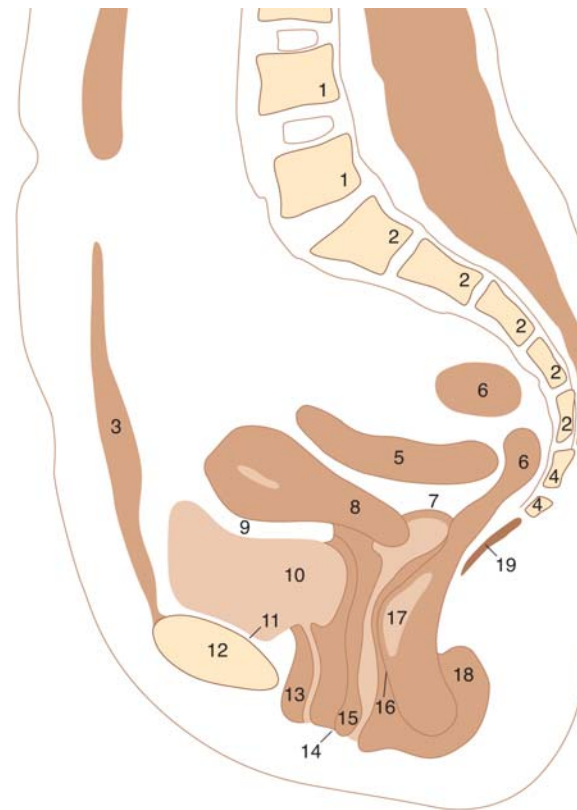

1. Vertebrae lumbales
2. Sacrum
3. M. rectus abdom.
4. Coccyx
5. Ileum
6. Rectum
7. Excavatio rectouterina (Douglas)
8. Uterus
9. Excavatio vesicouterina
10. Vesica urinaria

11. Spatium prevesicale (Retzius)
12. Os pubis
13. Urethra
14. Septum urethrovaginale
15. Vagina
16. Septum rectovaginale (aponeurosis peritoneo-perinealis)
17. Rectum, canalis analis
18. M. sphincter ani ext.
19. Lig. anococcygeum

Női medence, coronalis MRI felvétel



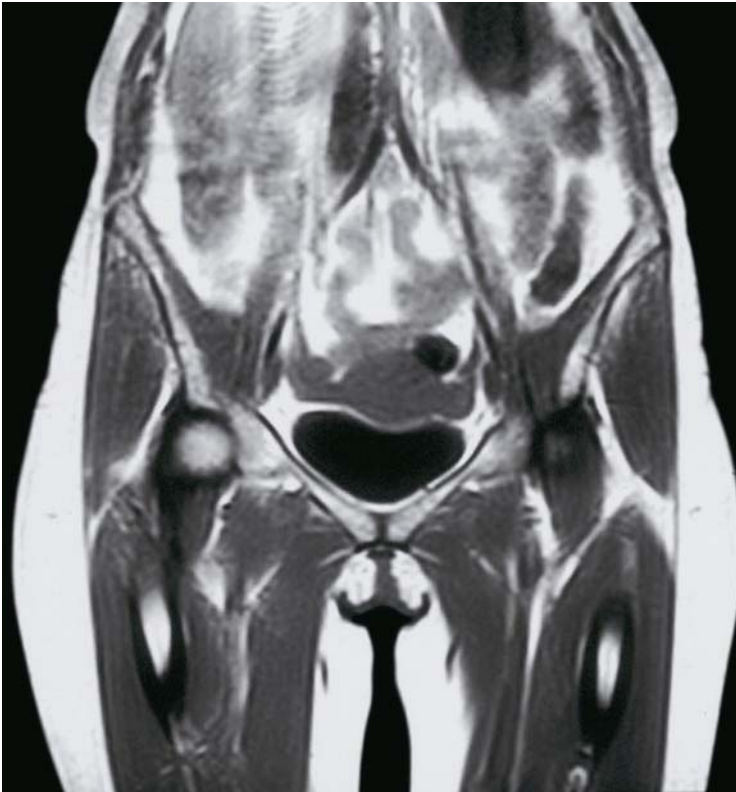

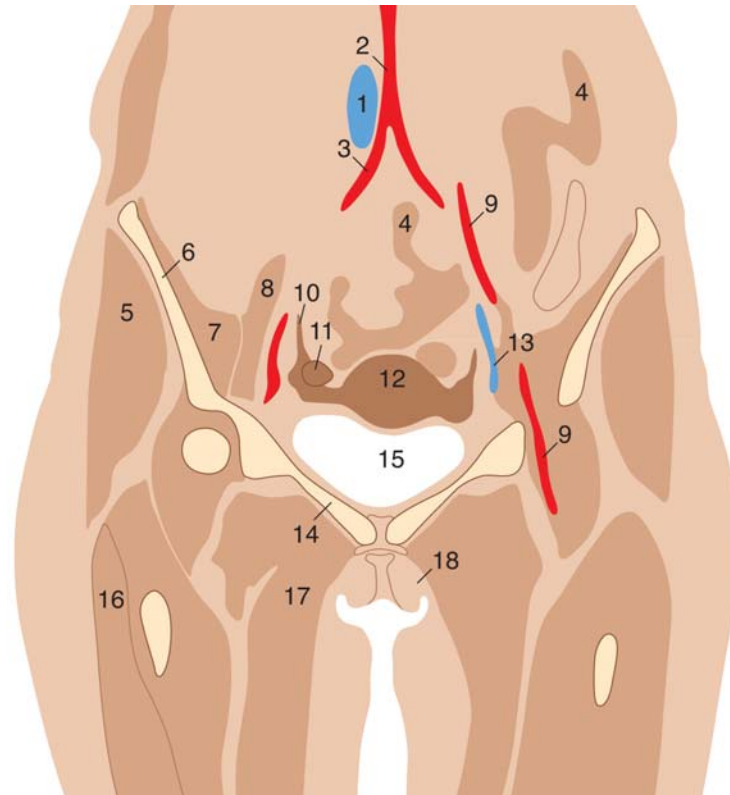

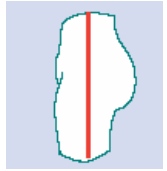

1. V. cava inf.
2. Aorta abdominalis
3. A. iliaca commun.
4. Ileum
5. M. gluteus med. et min.
6. Os ilium
7. M. iliacus
8. M. psoas maior
9. A. iliaca ext./ a. femoralis

10. Lig. suspensorium ovarii
11. Ovarium
12. Uterus
13. V. iliaca ext.
14. Os pubis
15. Vesica urinaria
16. Mm. extensores femoris
17. Mm. adductores femoris
18. Labia majora