HAS 2. teszt

1.

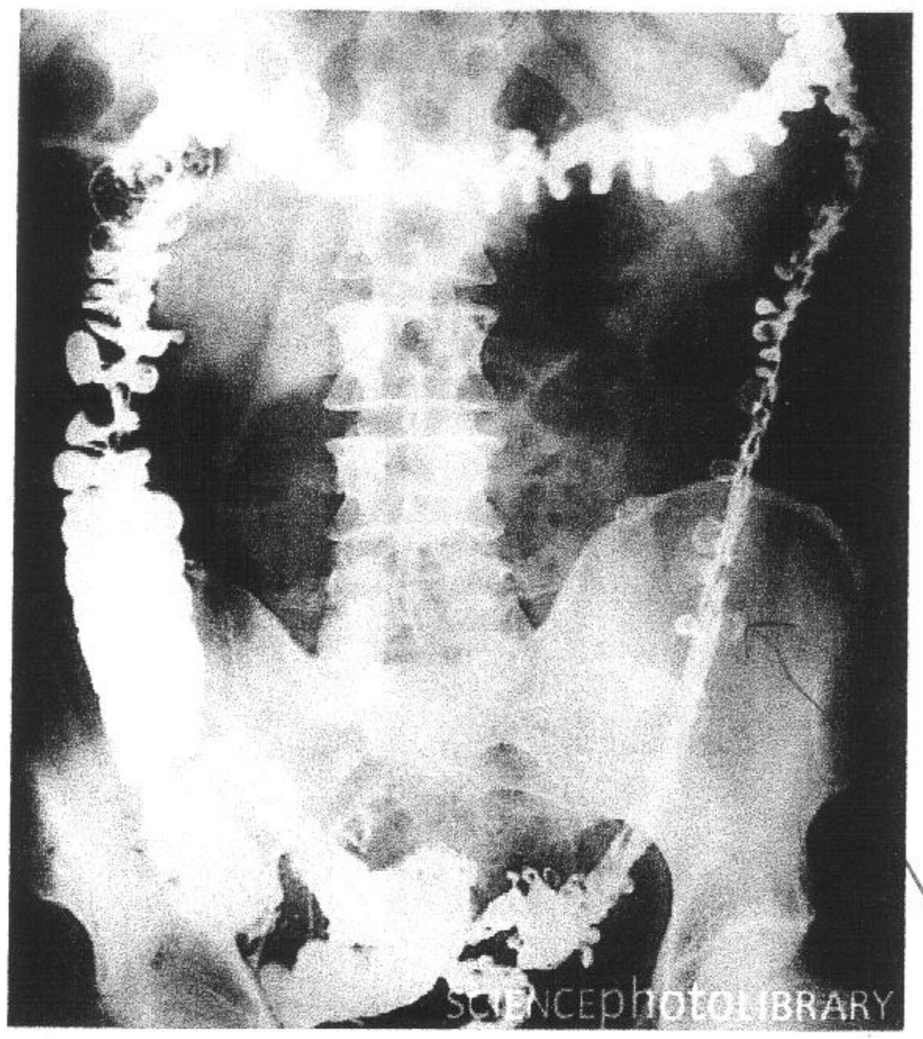

impor. kontrasztos CT ✓ divertikulosis

2.

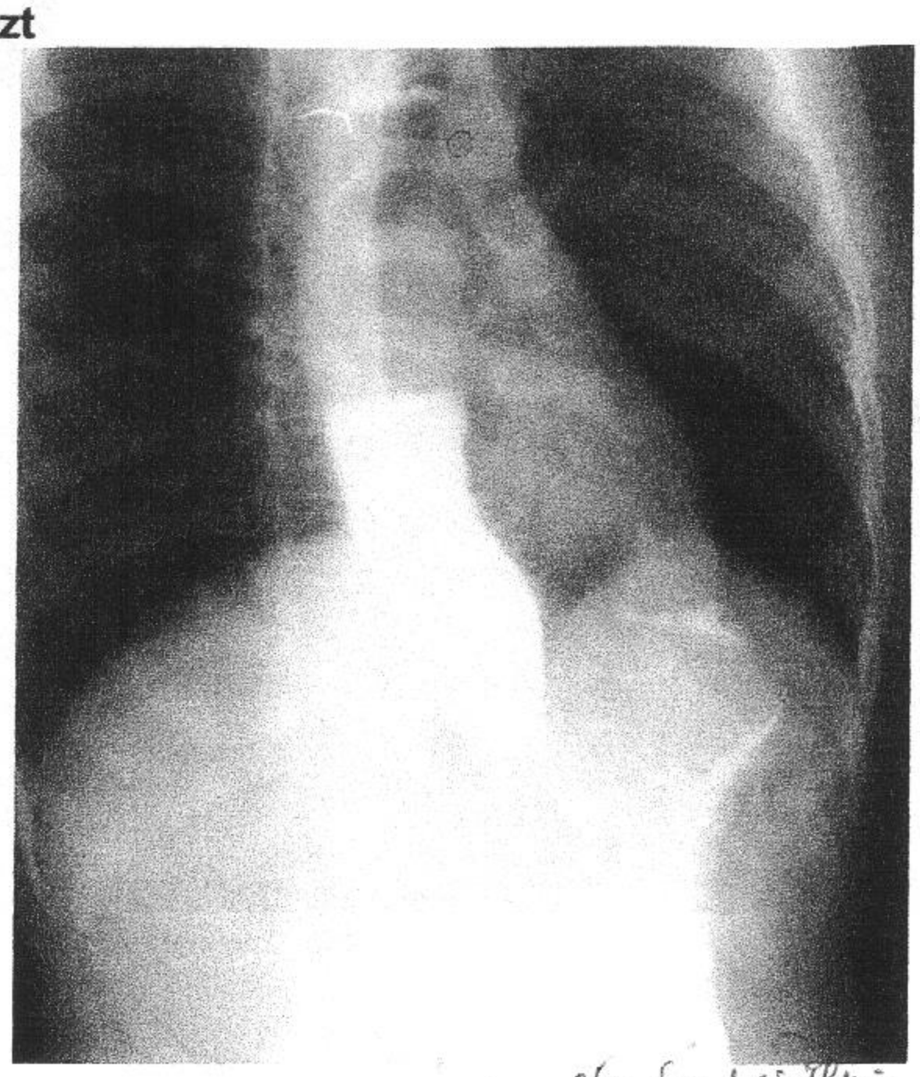

nyelési rtg. ✓ ezt vehet ki depresszió paraesophagealis hiatus hernia ✓

3.

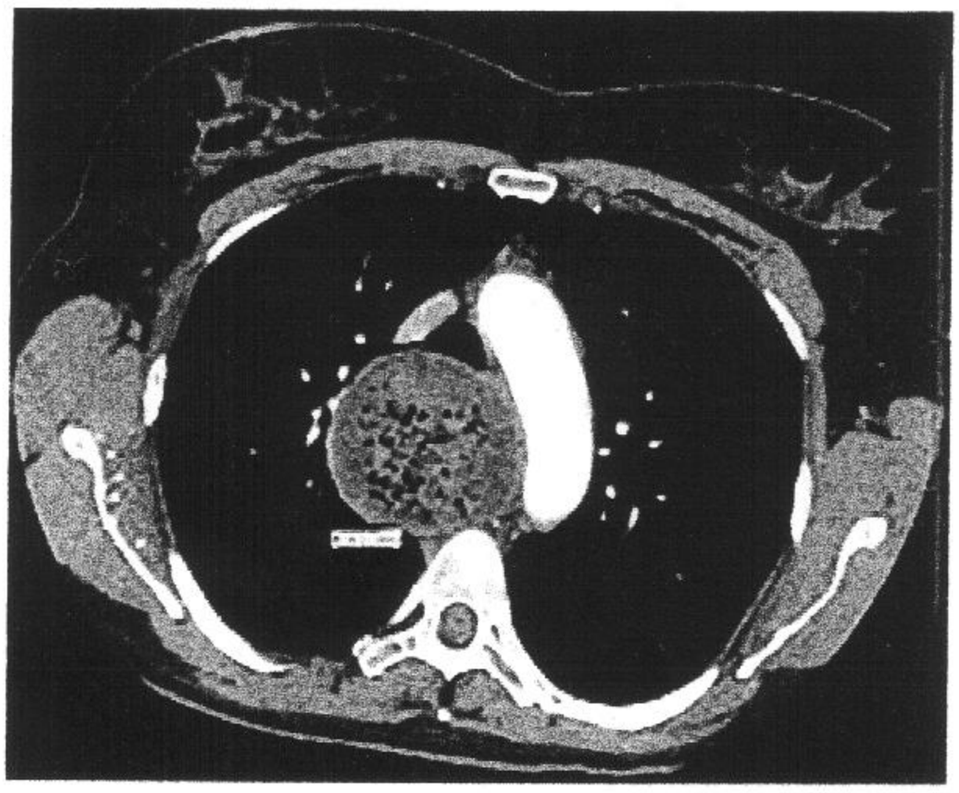

achalasia CT ✓
Ellenőrző: Tdg, divertikulum oesophagus

4.

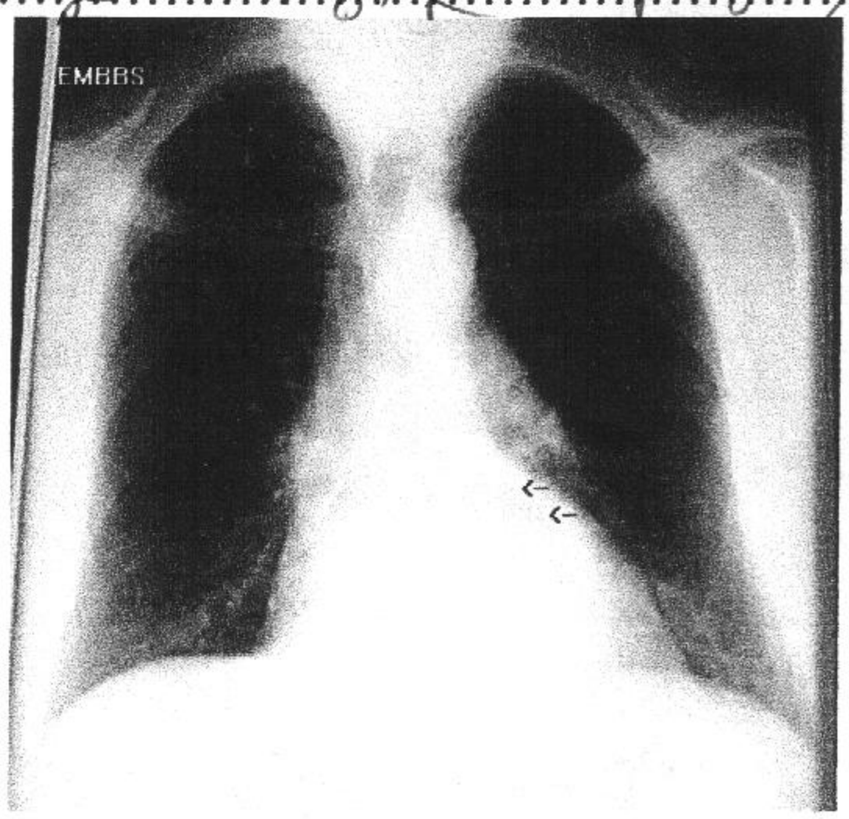

hiatus hernia ✓
Rtg.

5.

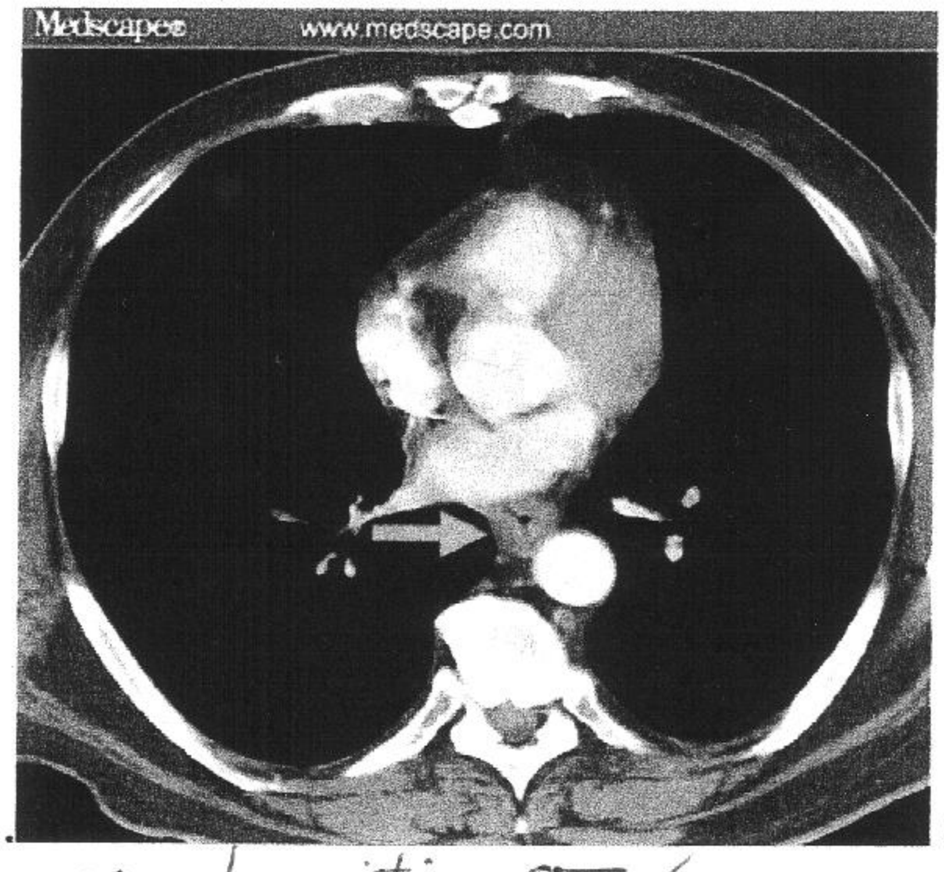

oesophagitis, CT ✓
Gyógyult tumor

6.

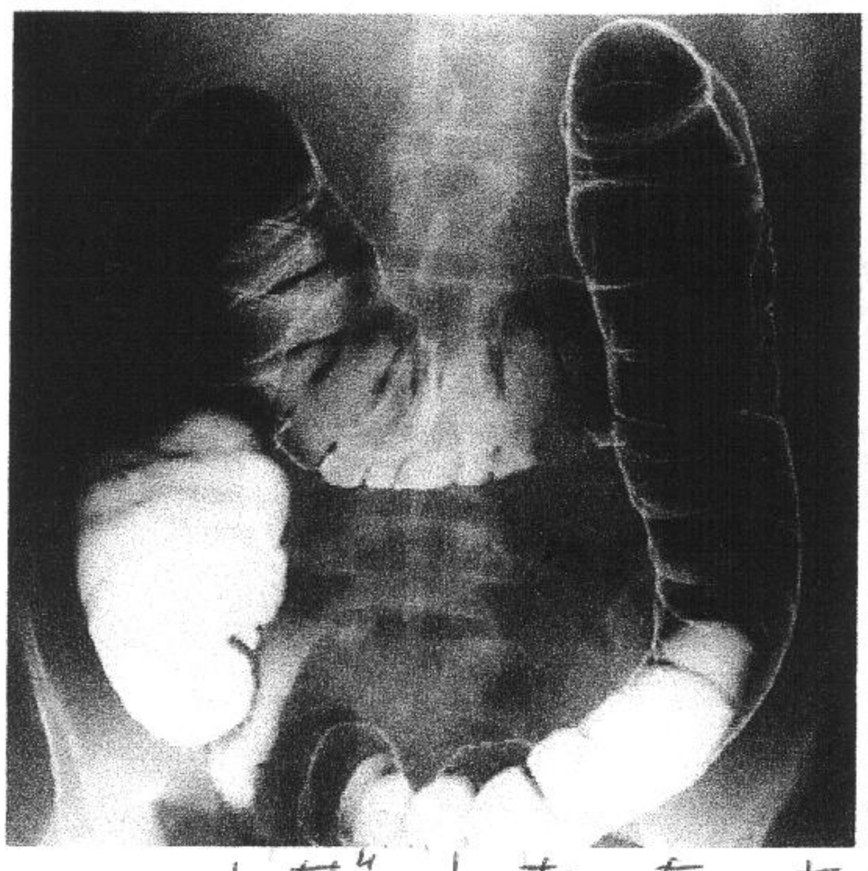

kettős kontrasztos rtg, meteorizmus
impor.