Csukló és kéz izomvizsgálata

Balogh Ildikó főisk.docens

m.extensor carpi ulnaris (ECU)



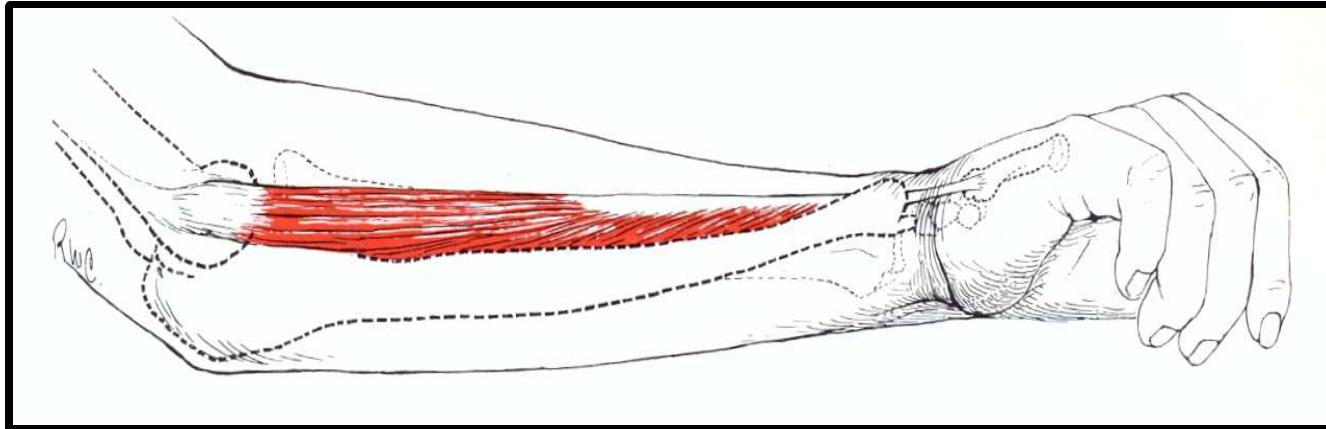

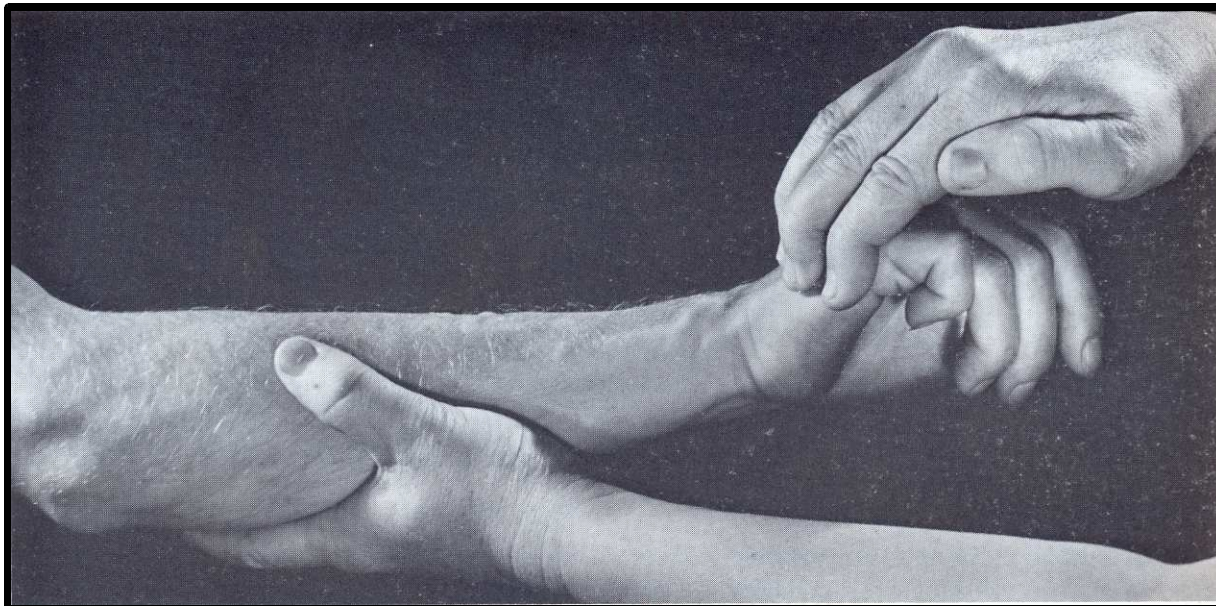

m.extensor carpi radialis longus (ECRL)
m.extensor carpi radialis brevis (ECRB)



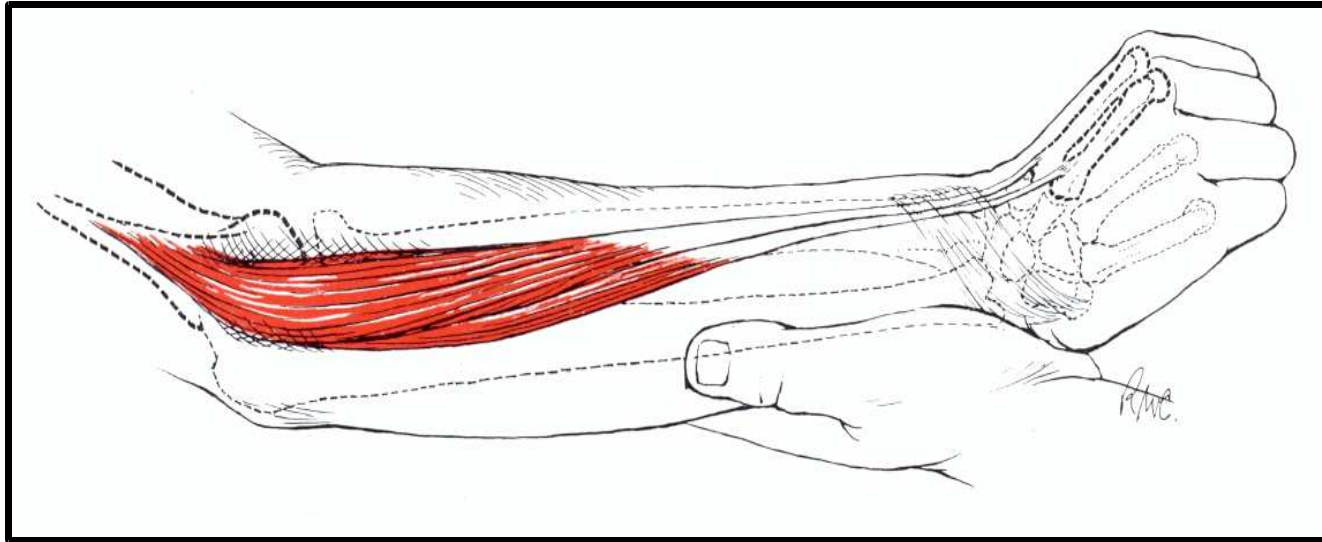

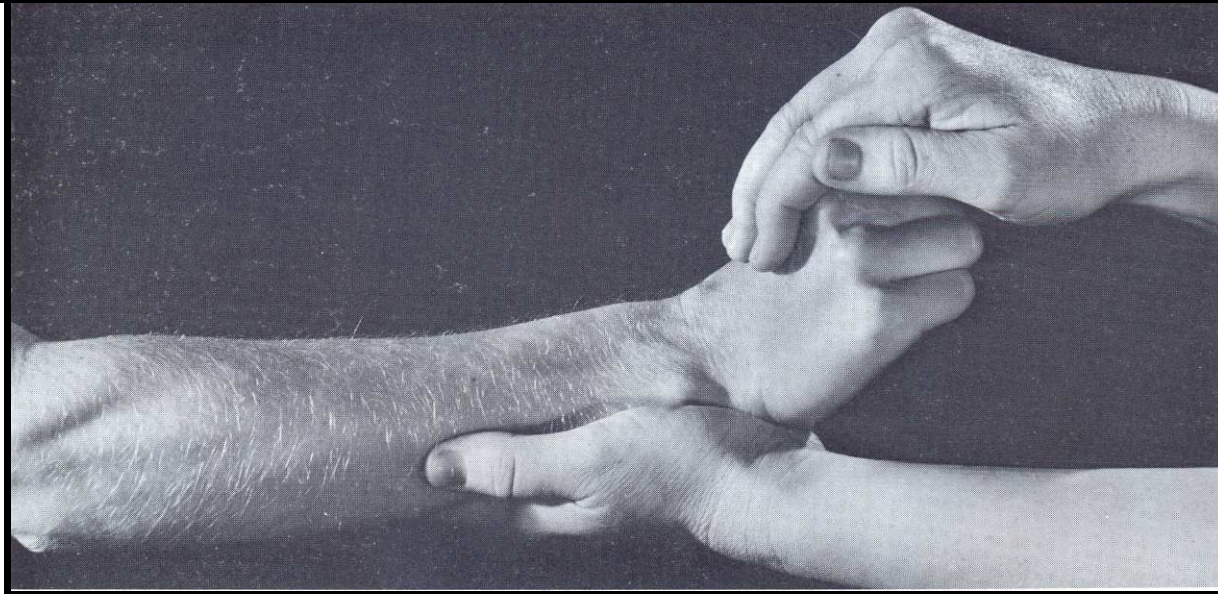

m.flexor carpi ulnaris (FCU)



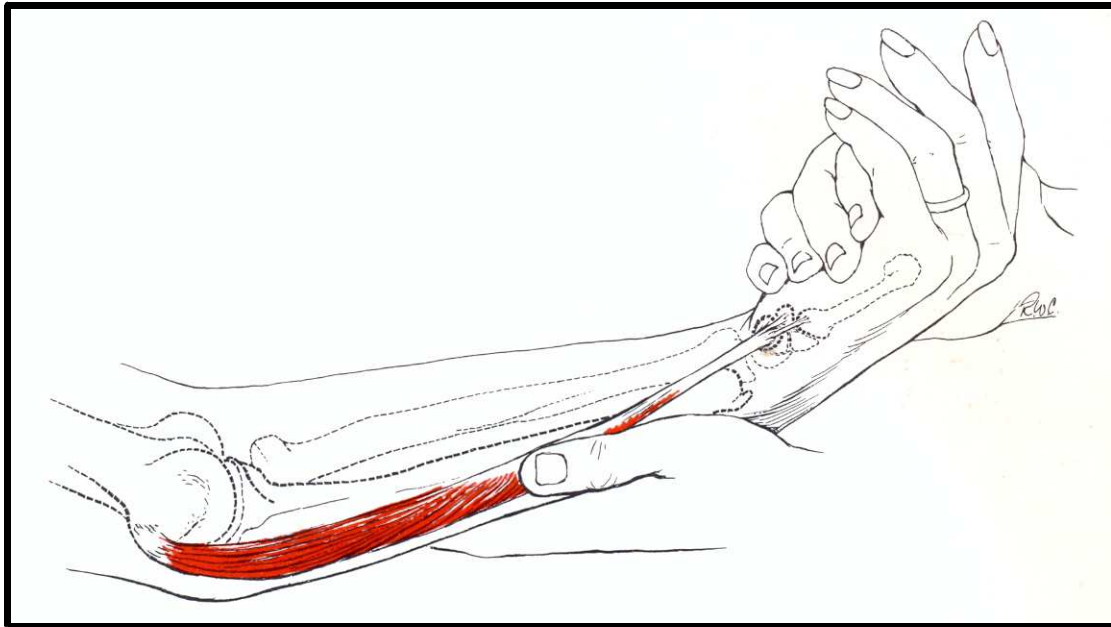

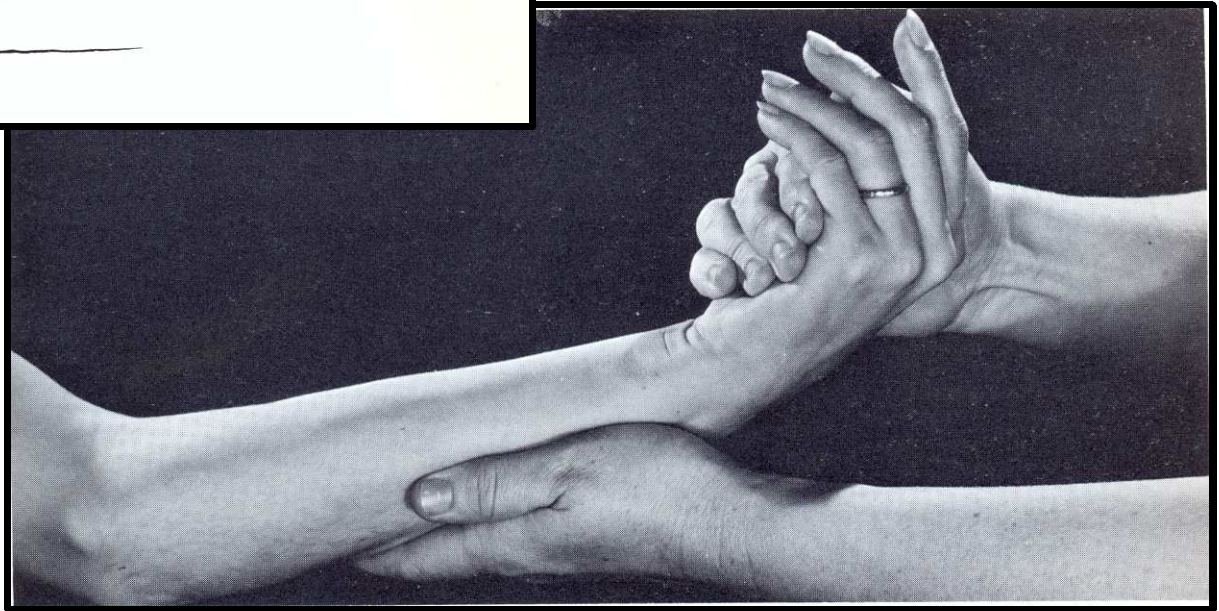

m.flexor carpi radialis (FCR)



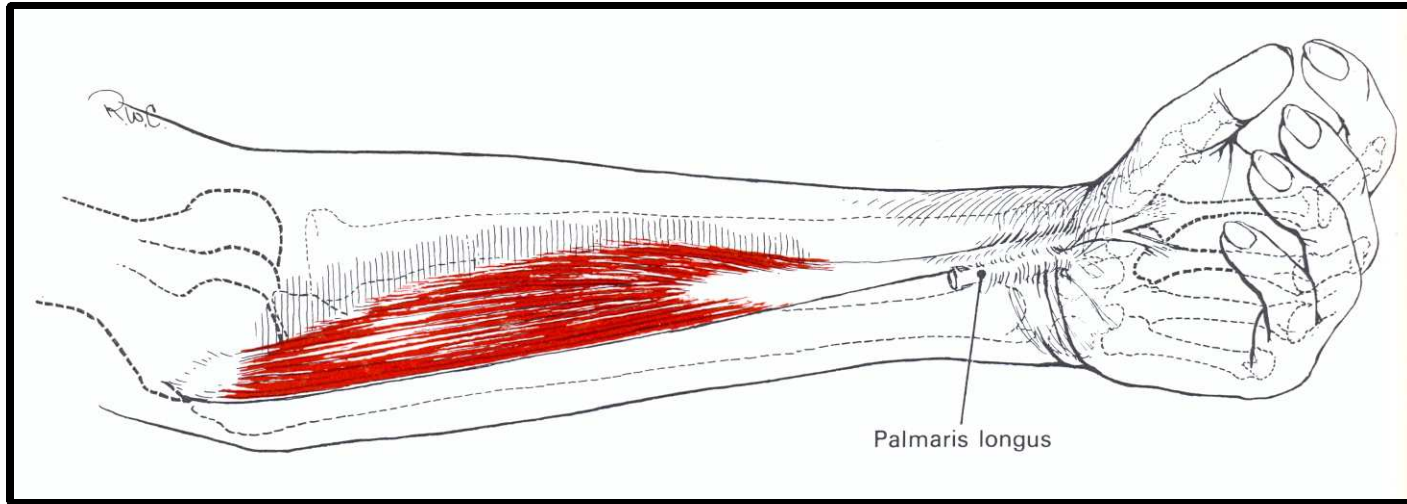

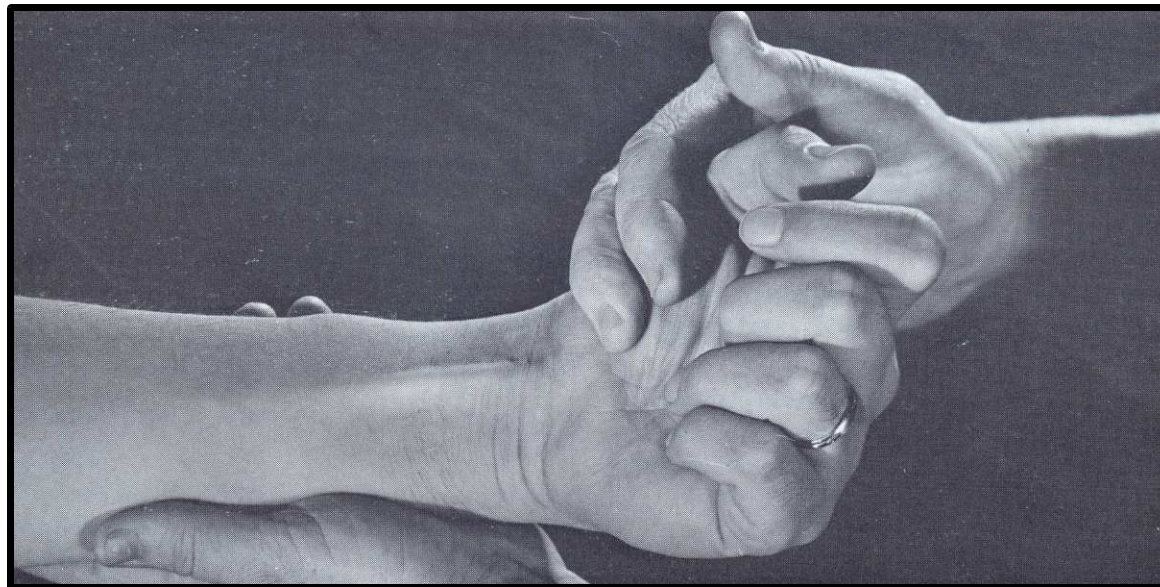

m.palmaris longus (PL)



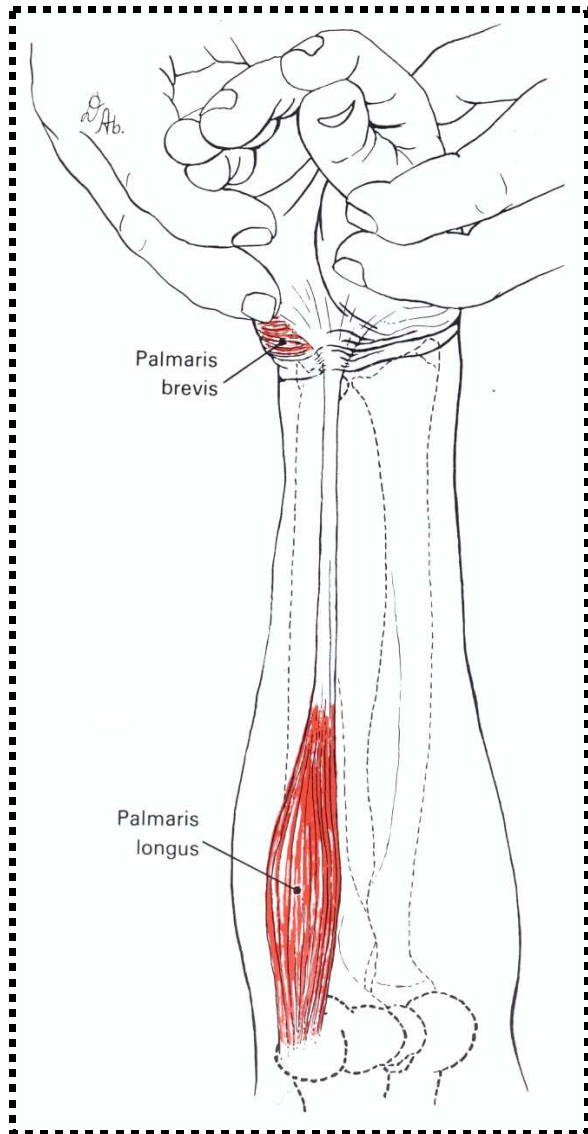

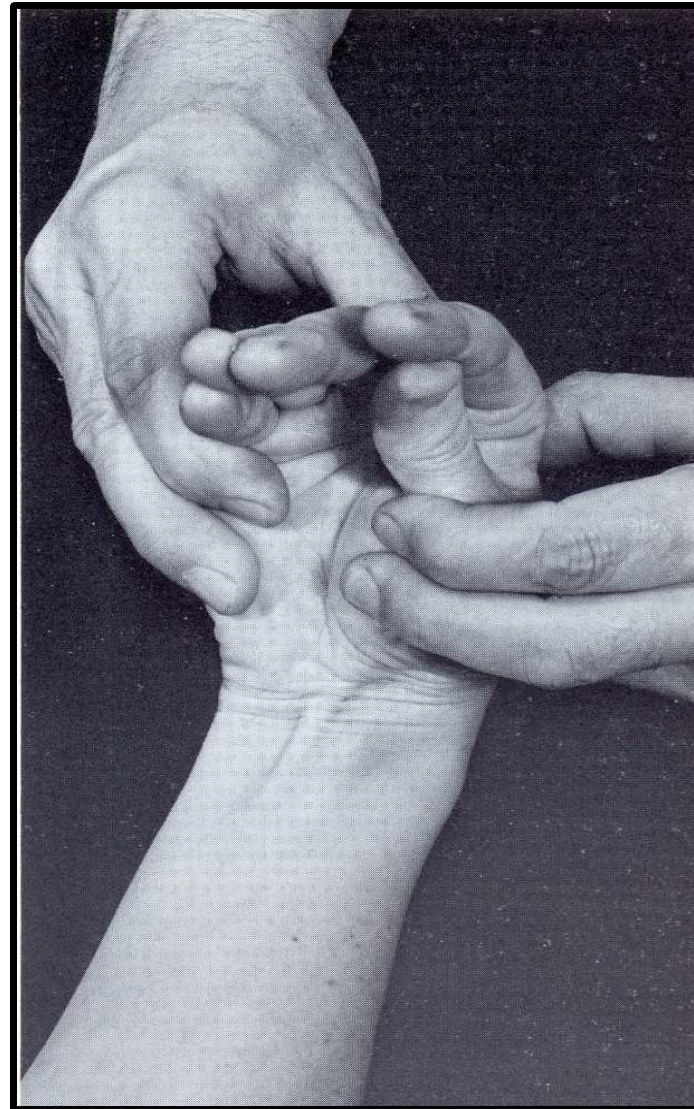

m.flexor digitorum profundus (FDP)



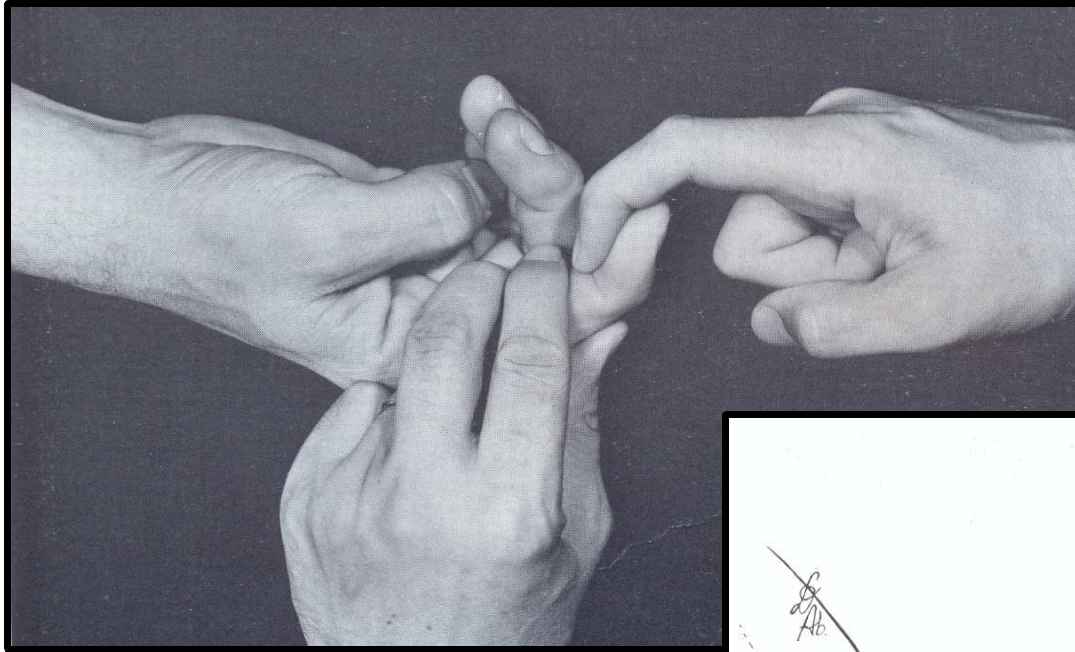

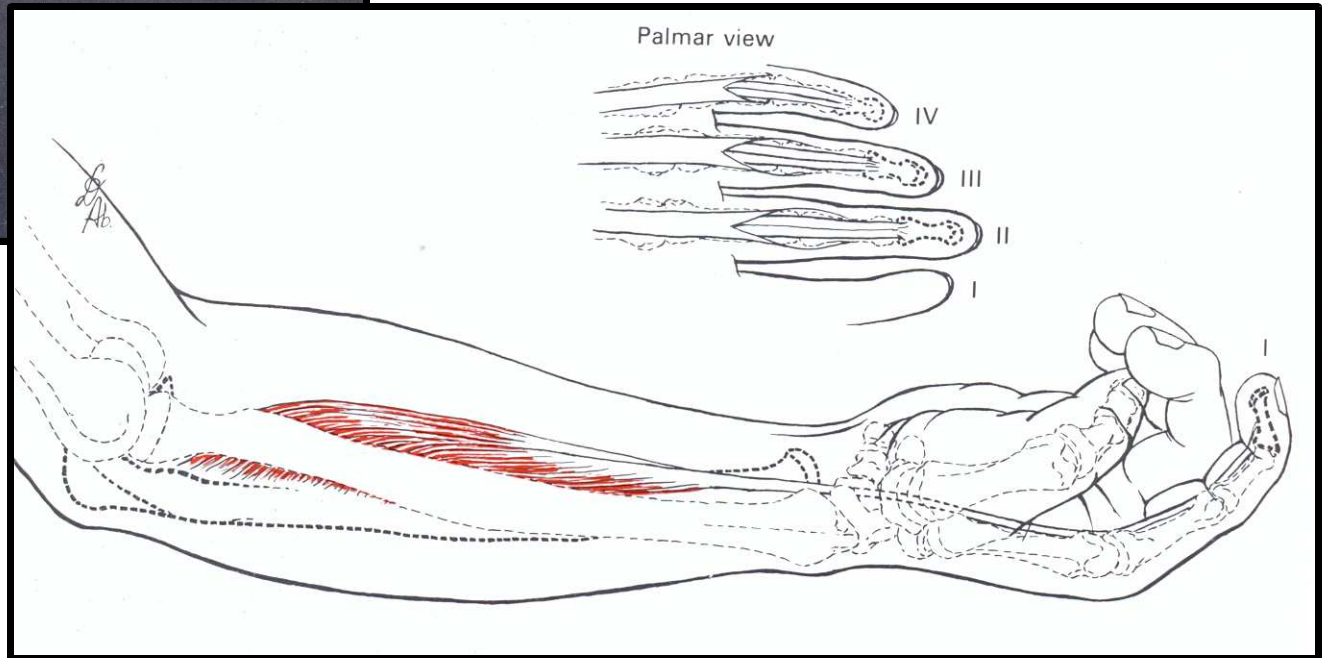

m.flexor digitorum superficialis (FDS)



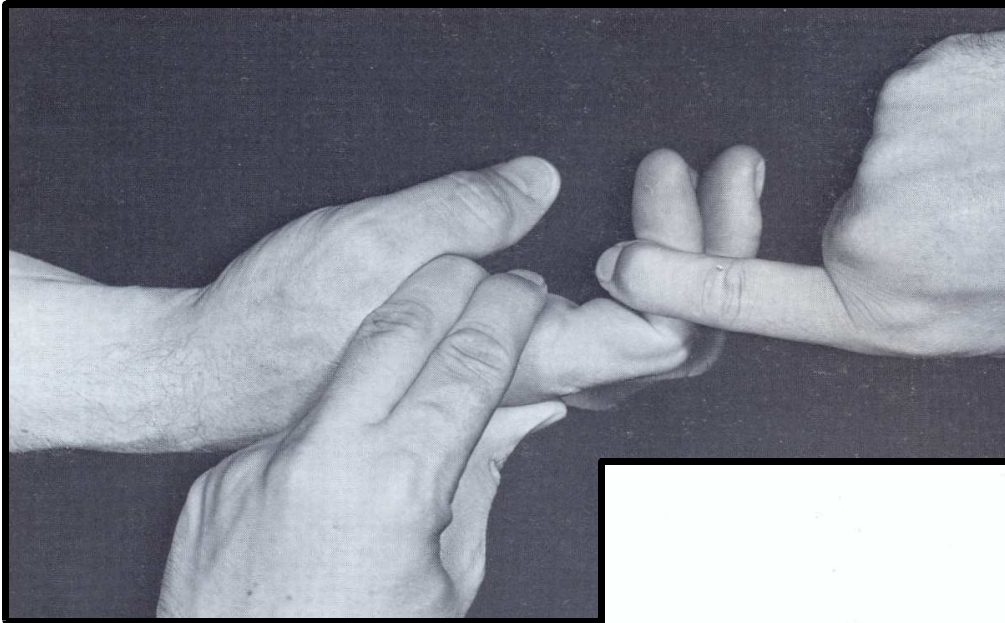

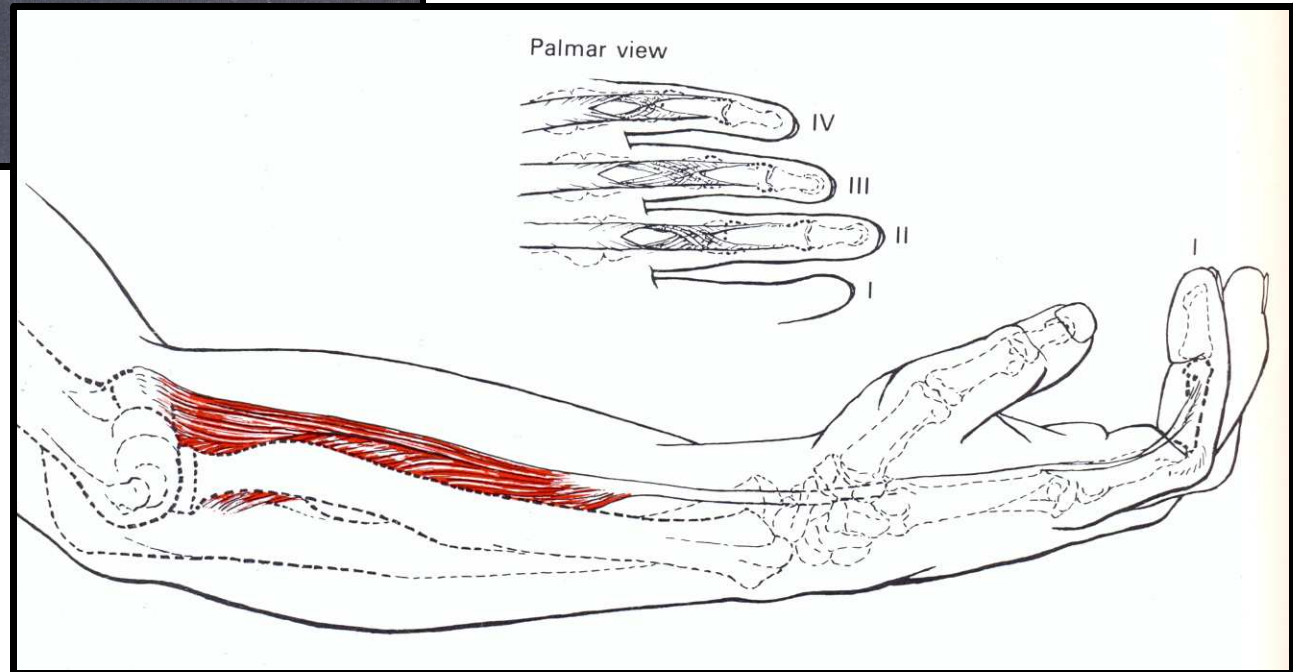

m.extensor digitorum communis (EDC)

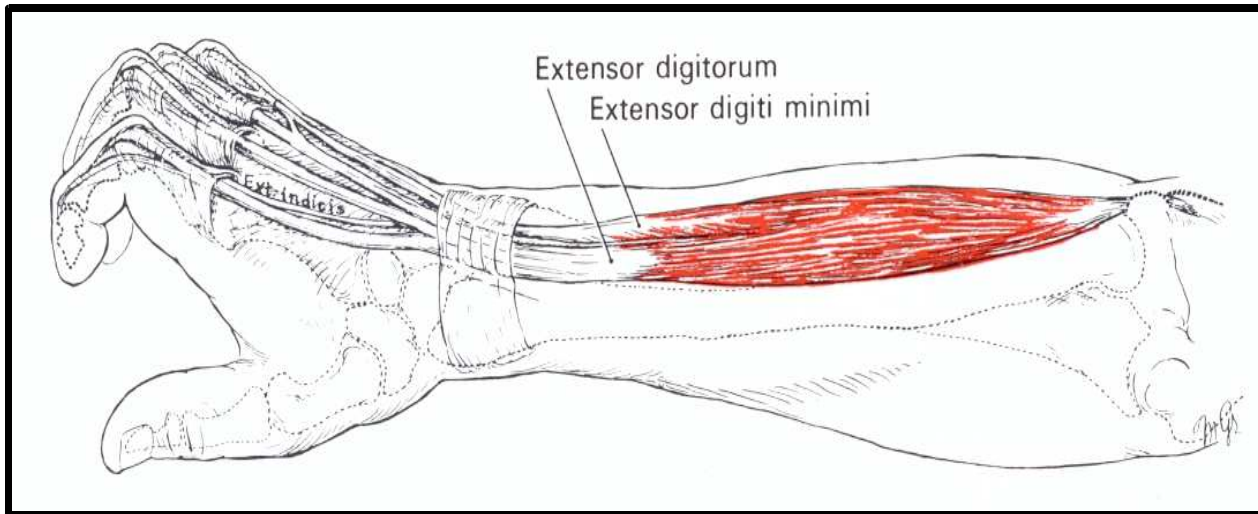

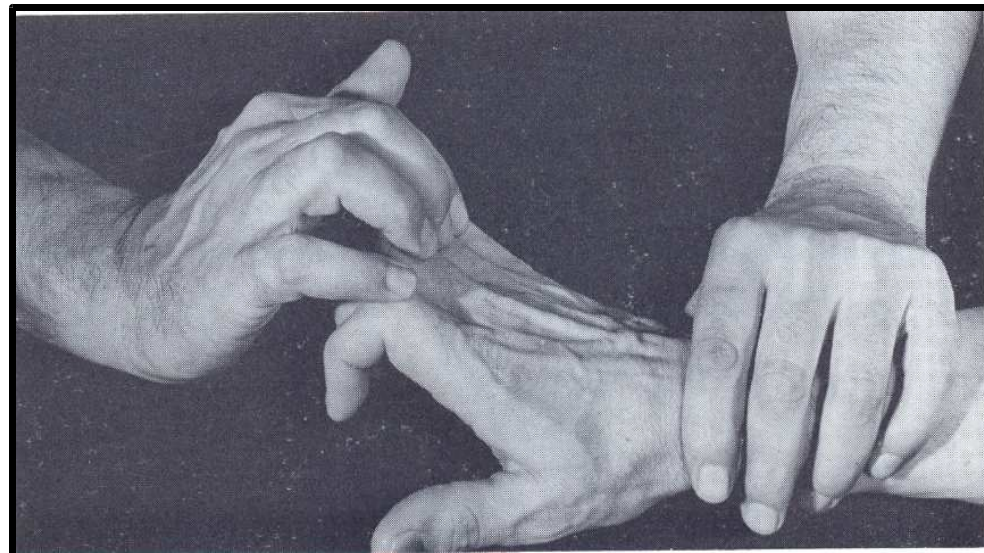

Hosszú extenzorok:

→ m. extensor digitorum communis (EDC)

→ m. extensor indicis (EI)

→ m. extensor digiti minimi



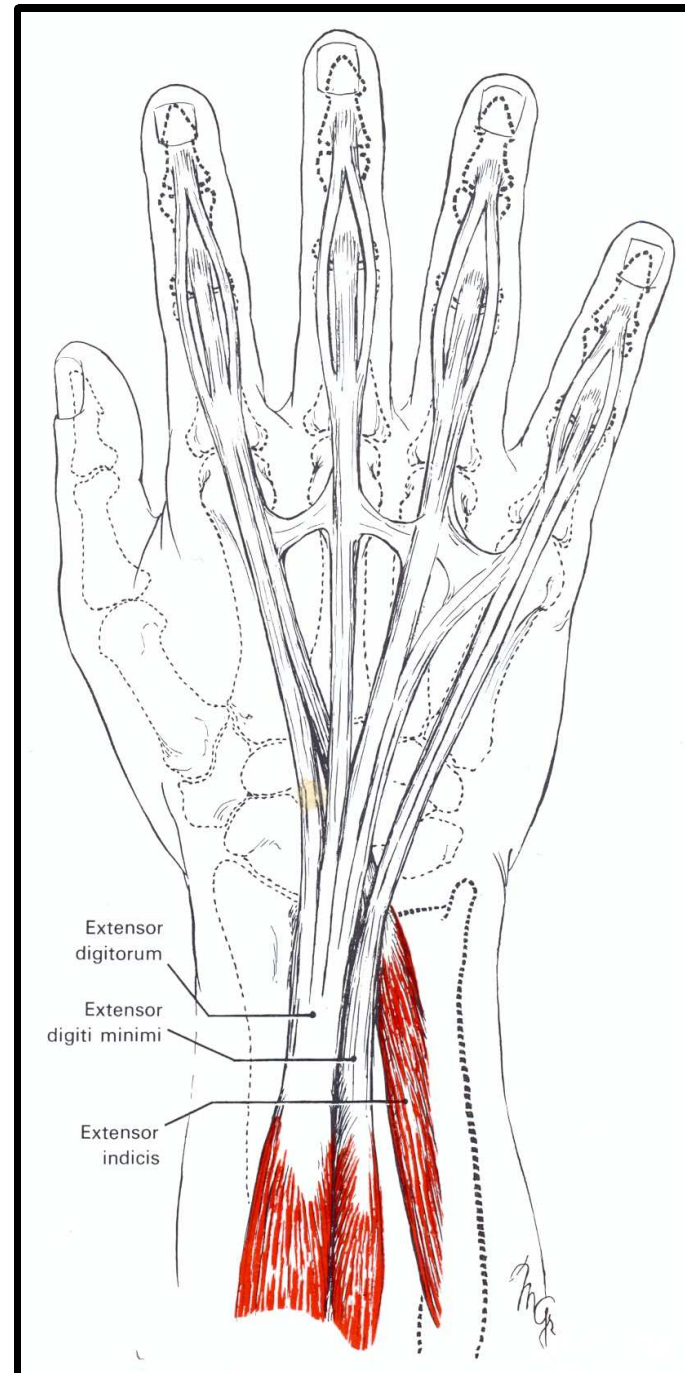

Dorzális interoszeusok



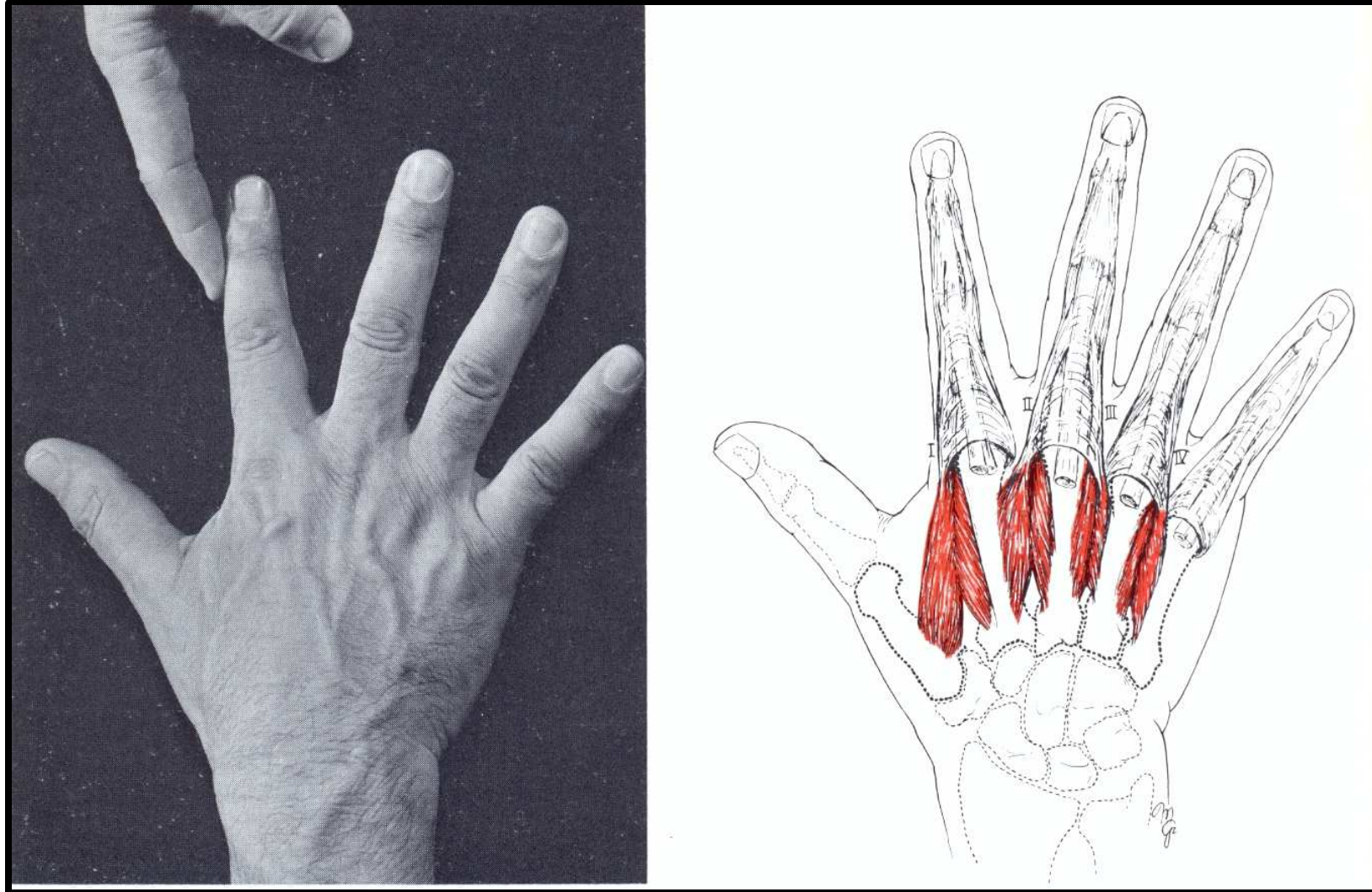

Volaris interosseusok



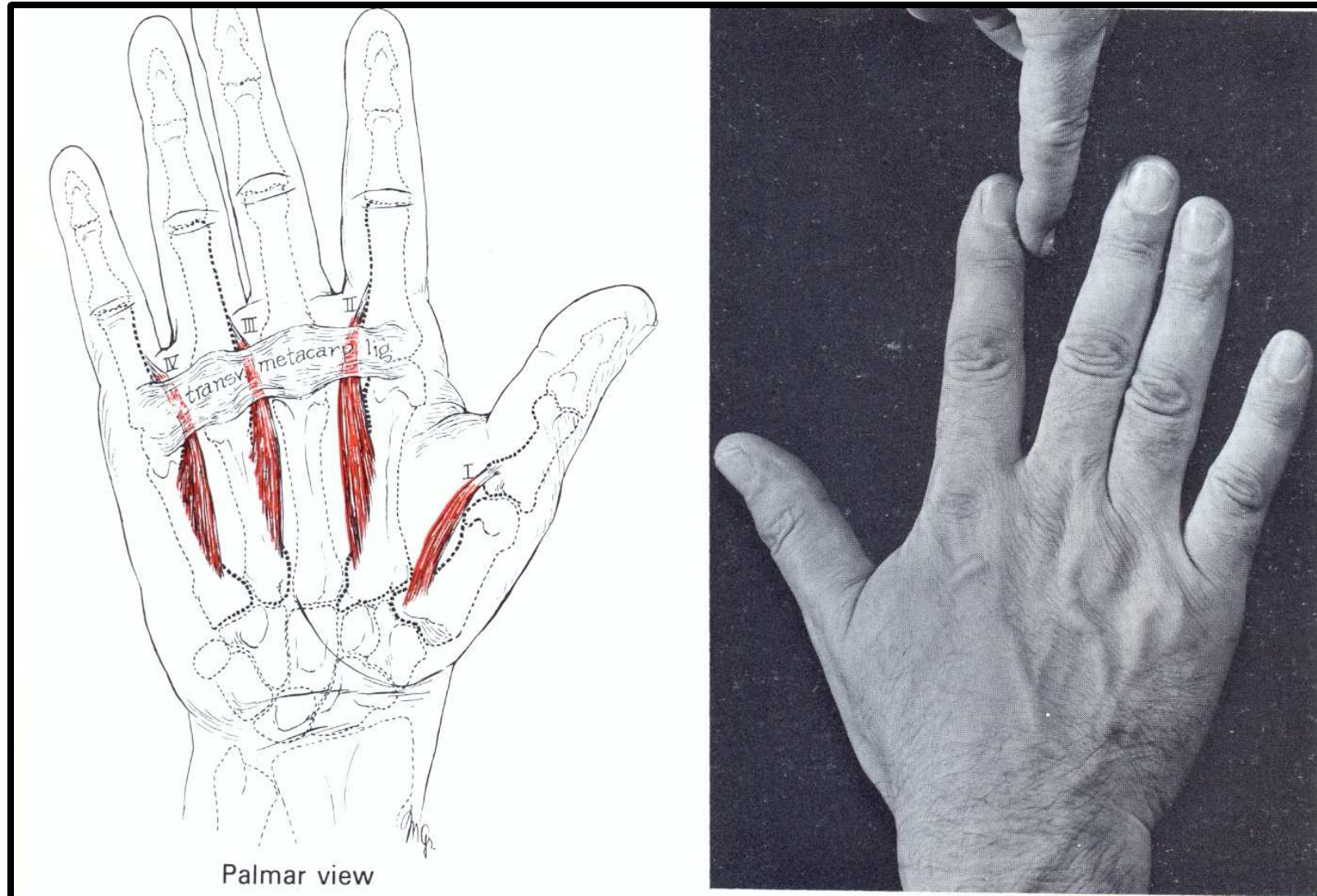

mm.lumbricales



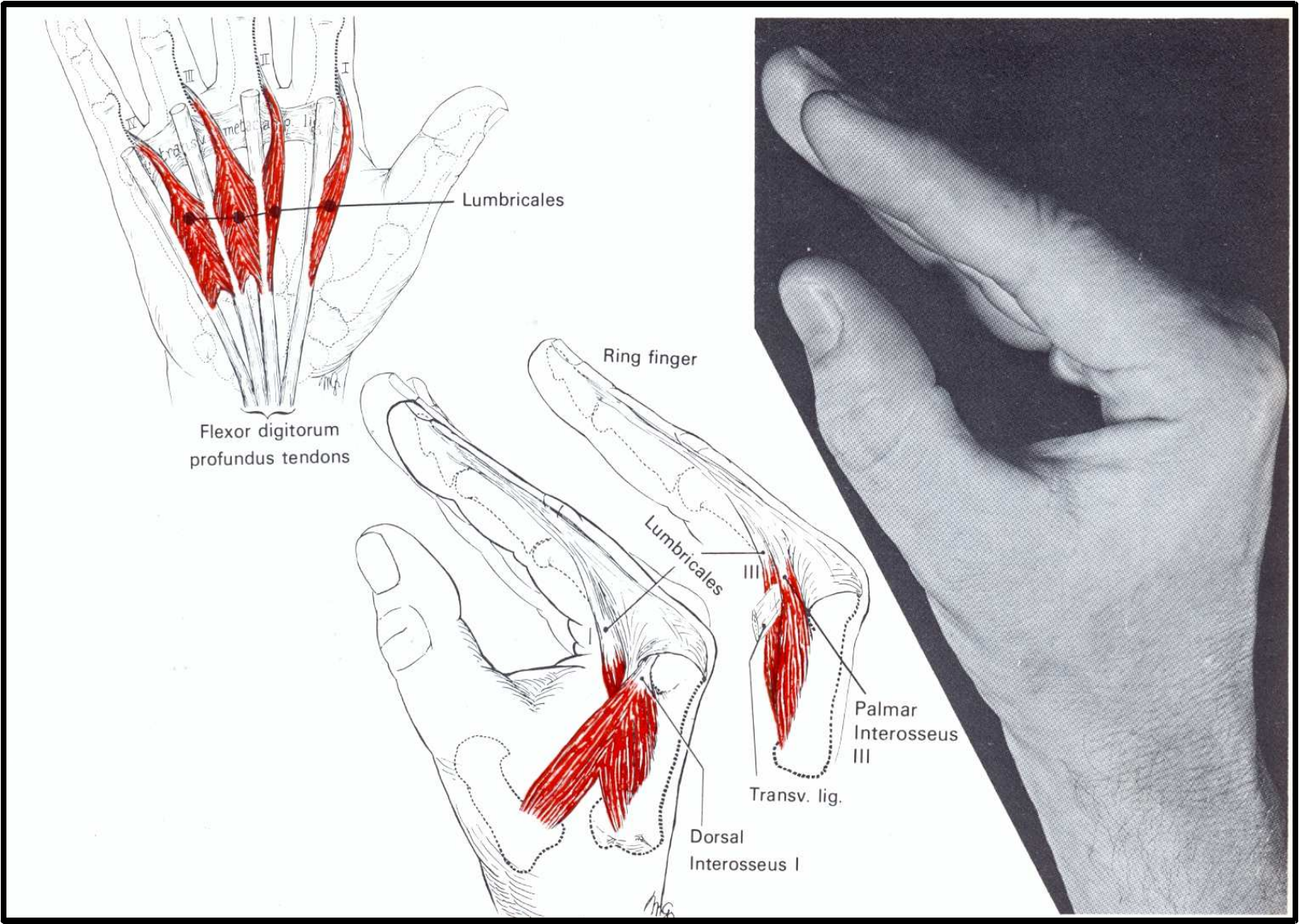

m.abductor digiti minimi (ADM)



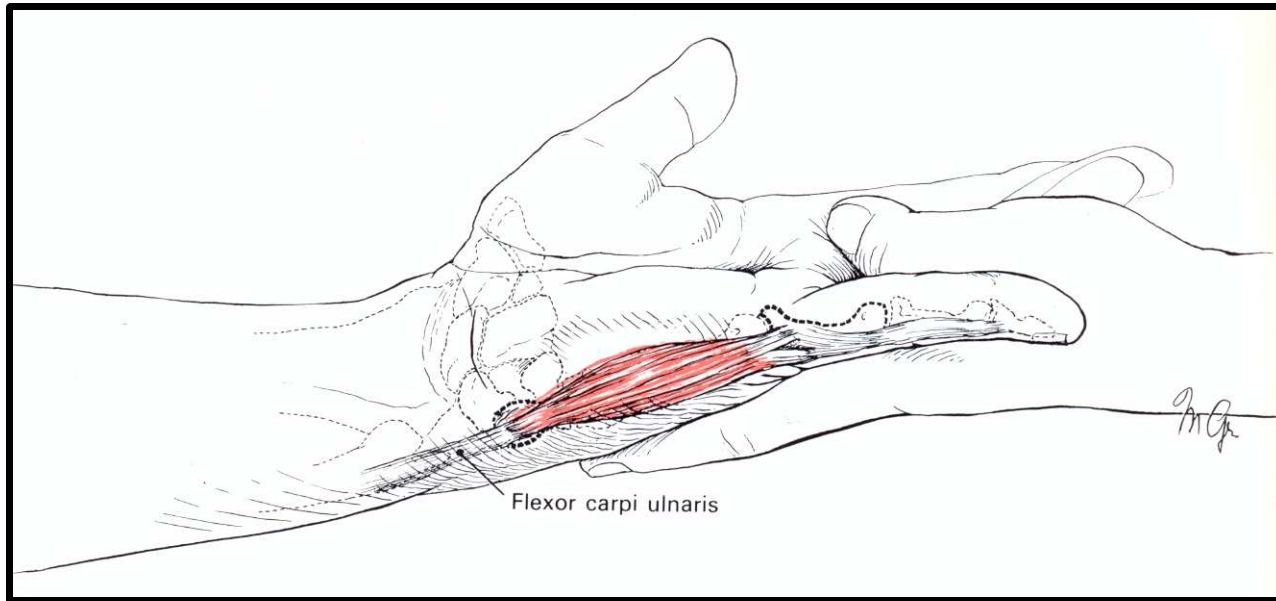

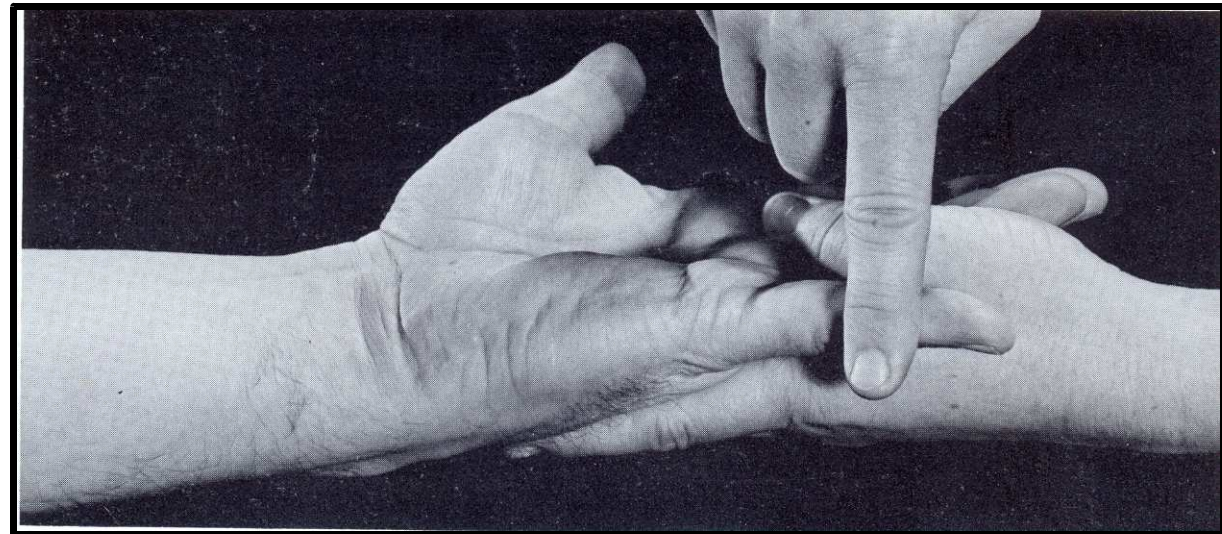

m.flexor digiti minimi (FDM)



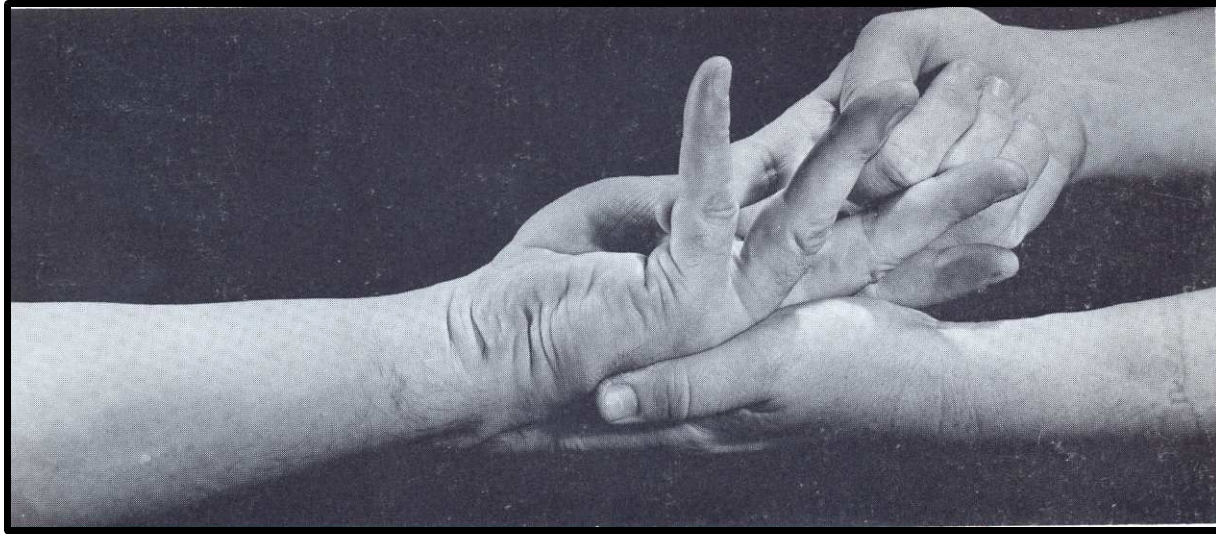

m.opponens digiti minimi (ODM)



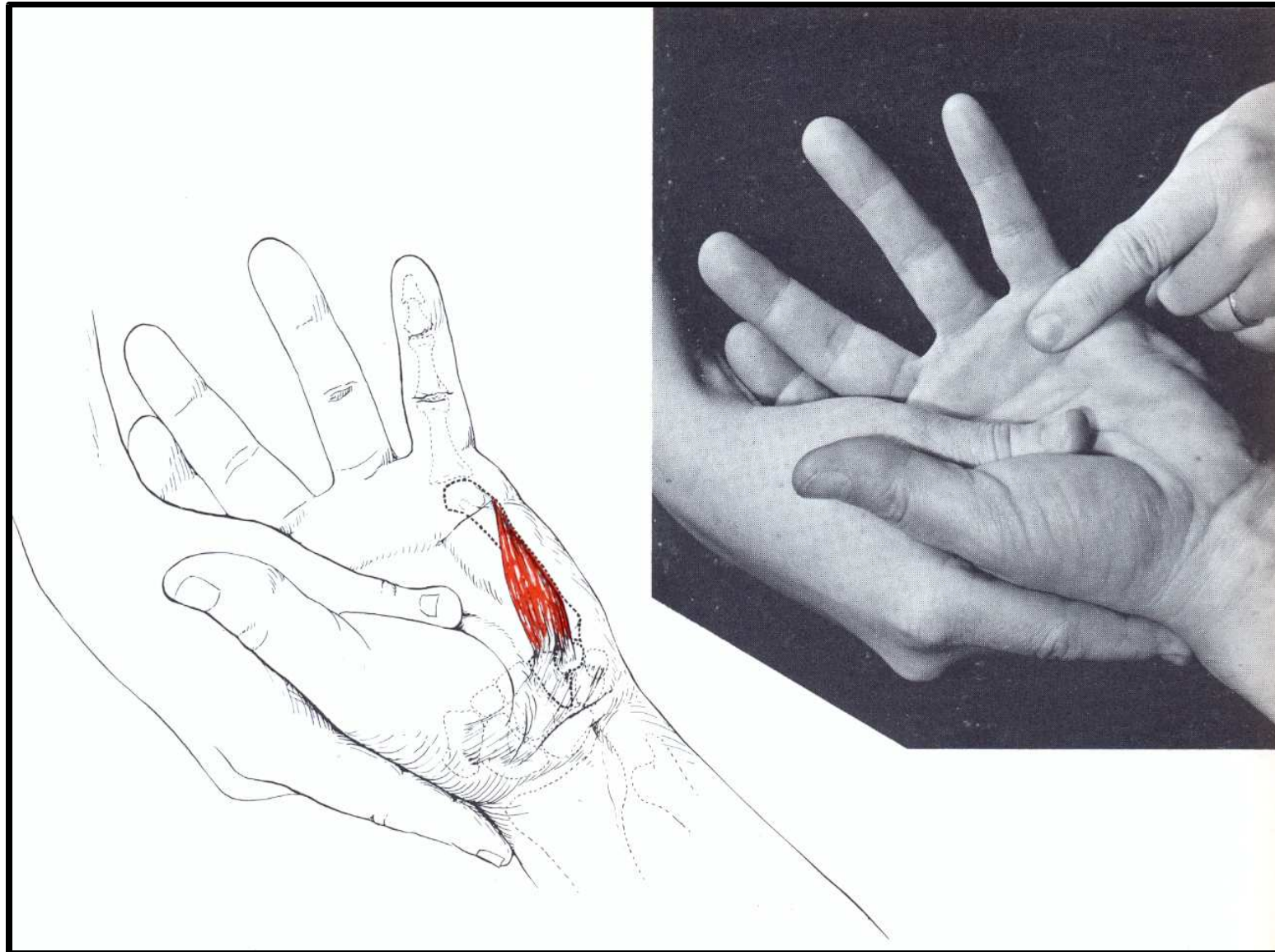

m.extensor pollicis longus (EPL)



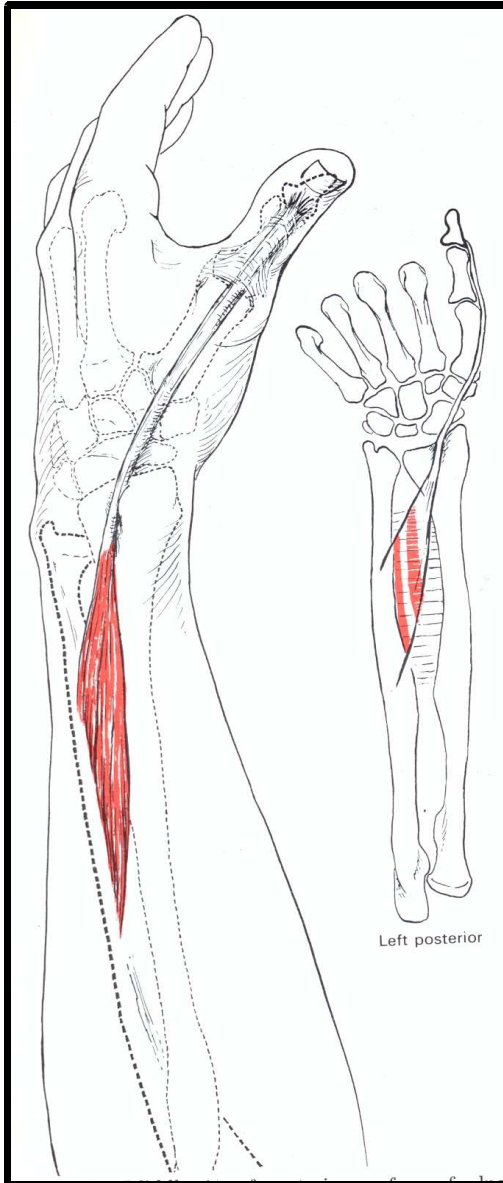

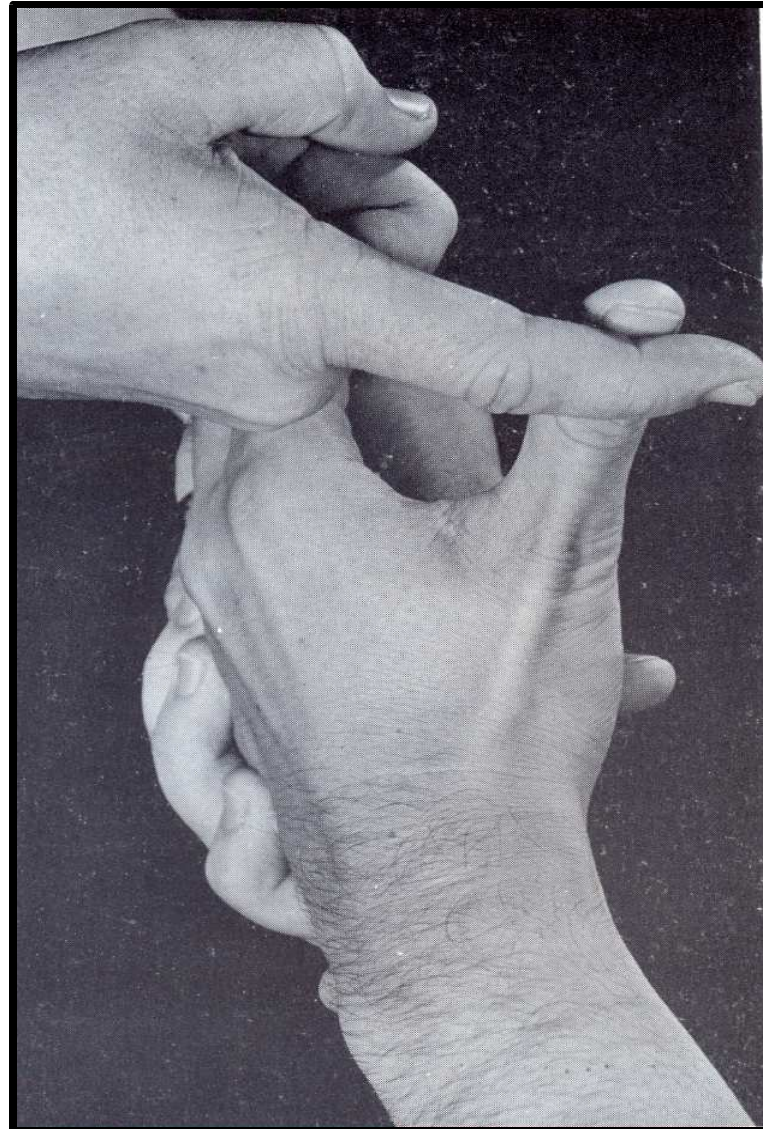

m.extensor pollicis brevis (EPB)



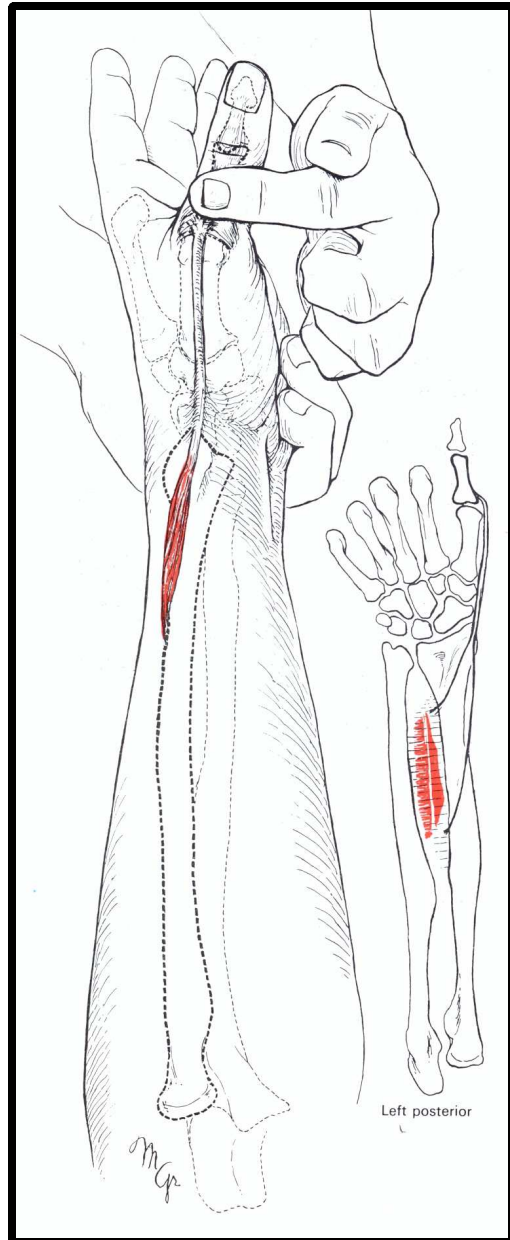

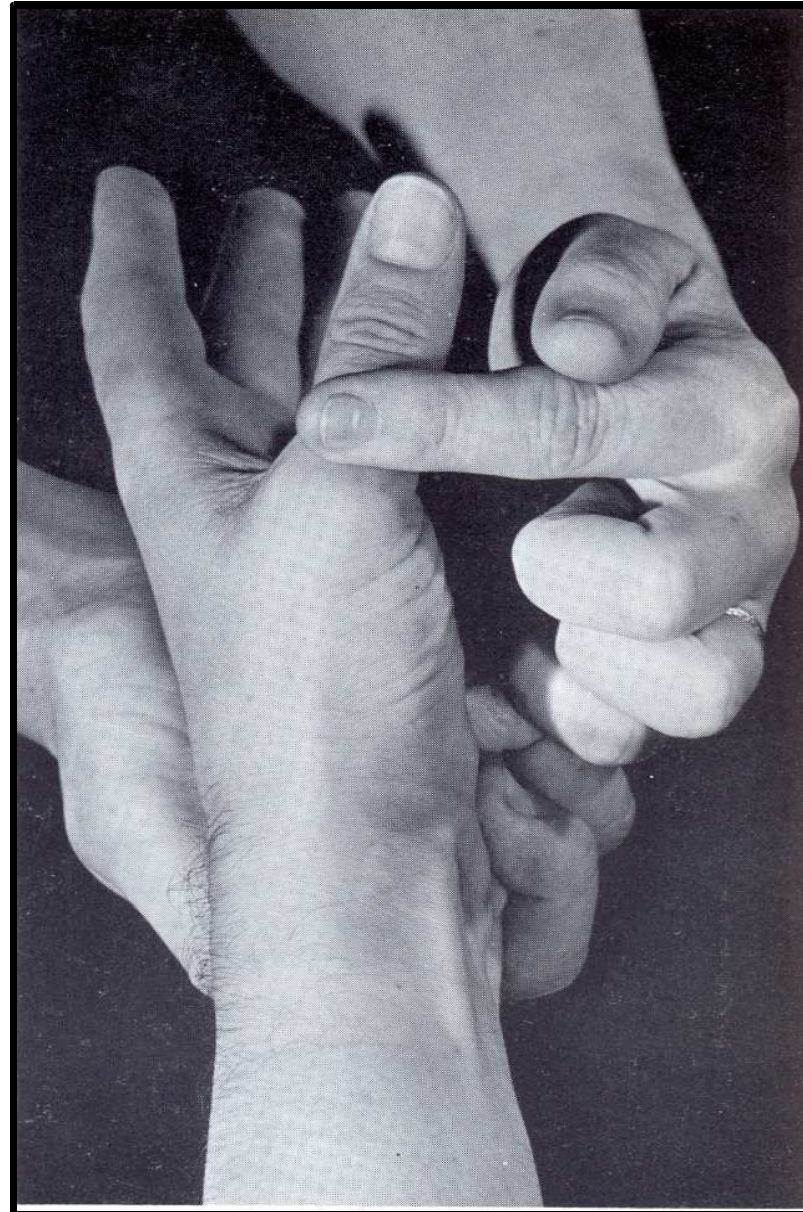

m.abductor pollicis longus (APL)



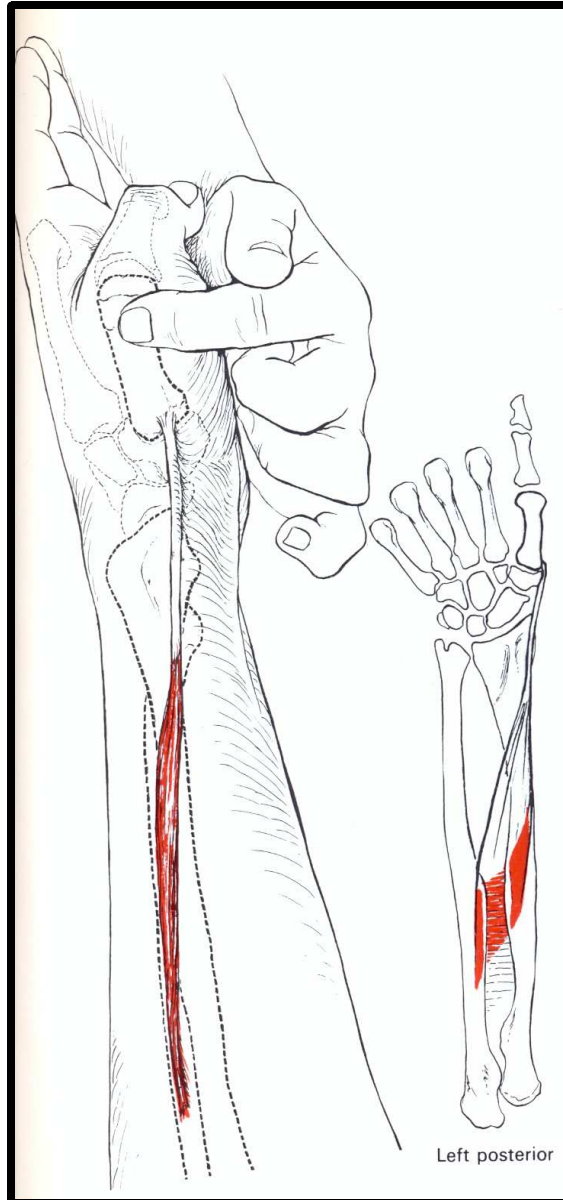

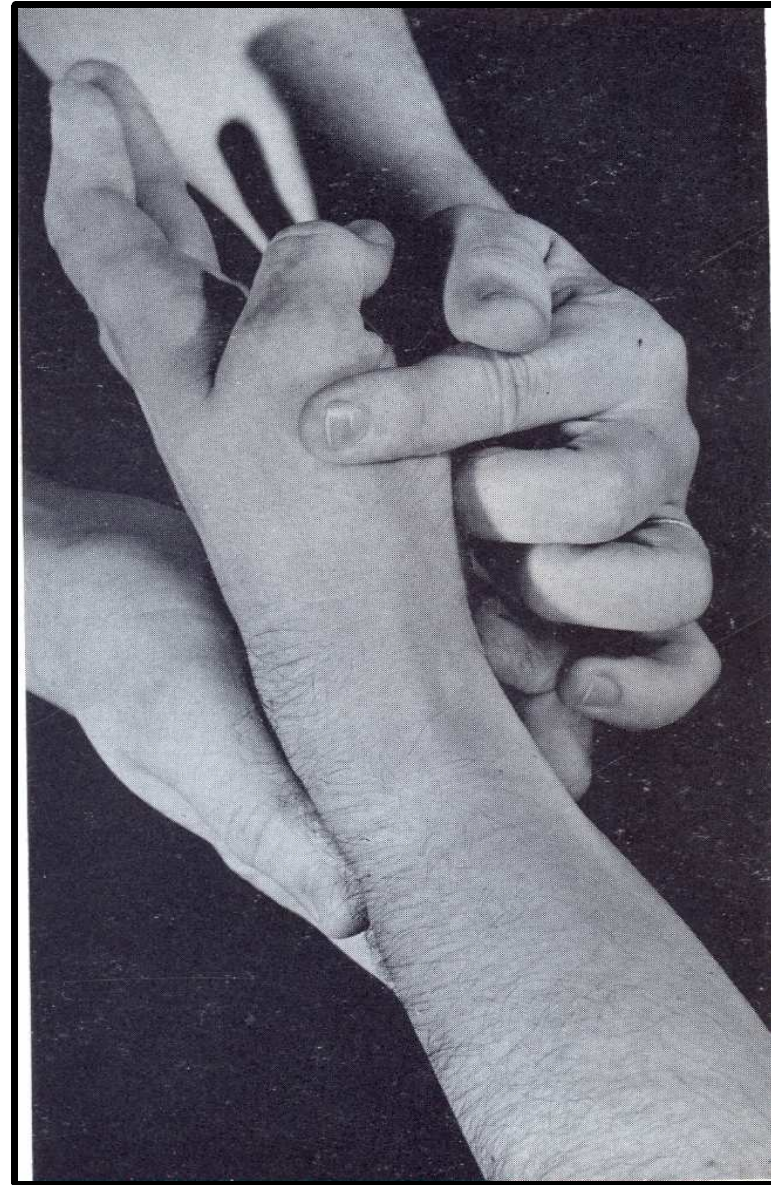

m.flexor pollicis longus (FPL)



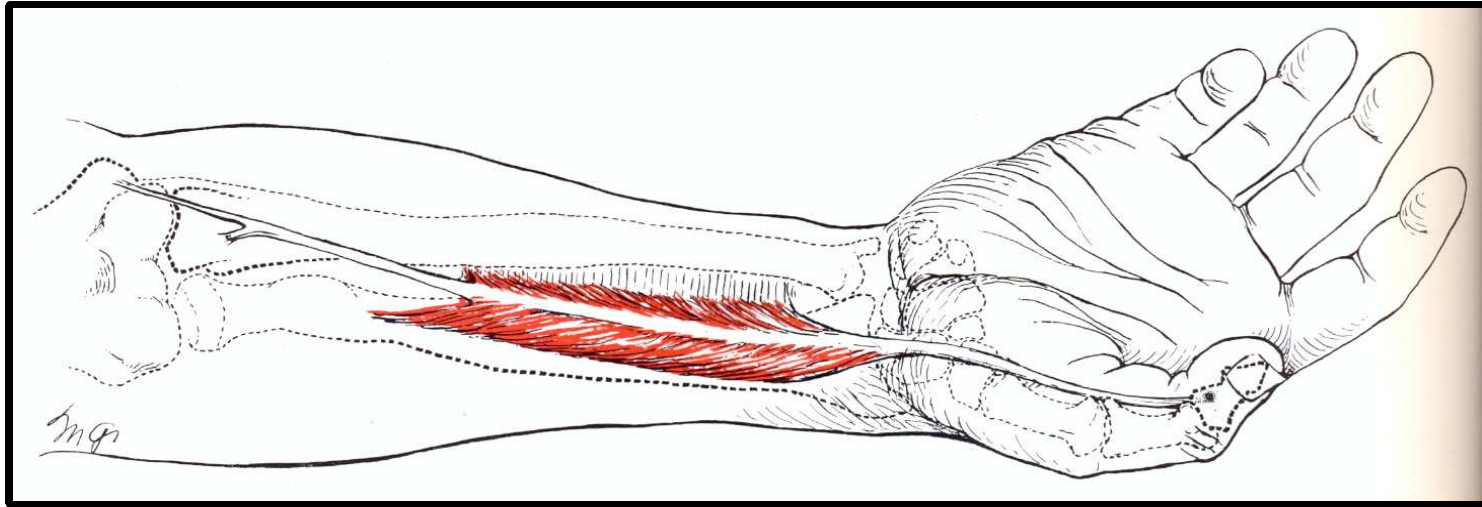

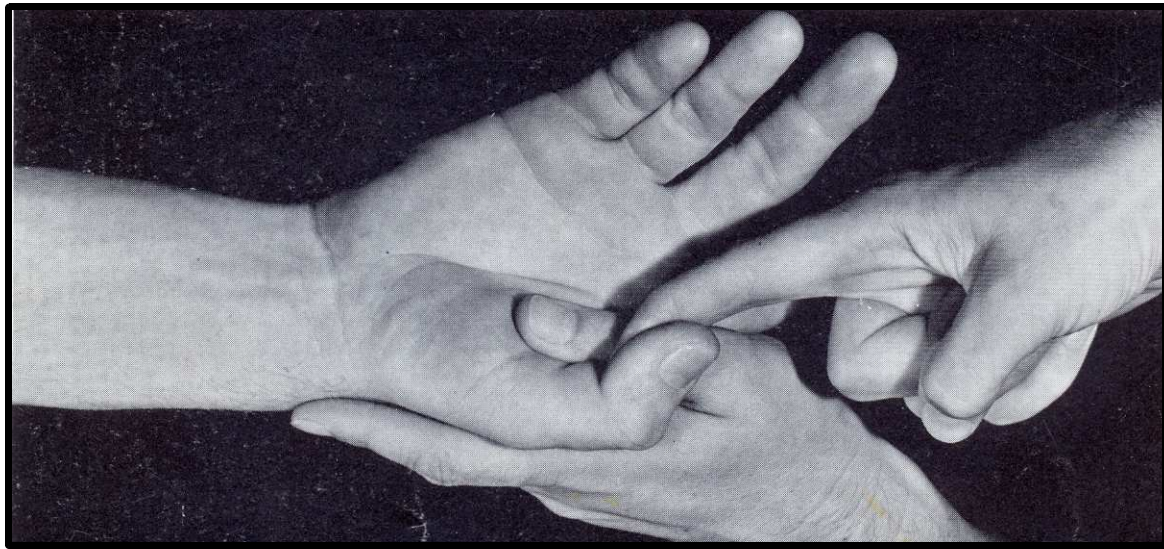

m.abductor pollicis brevis (APB)



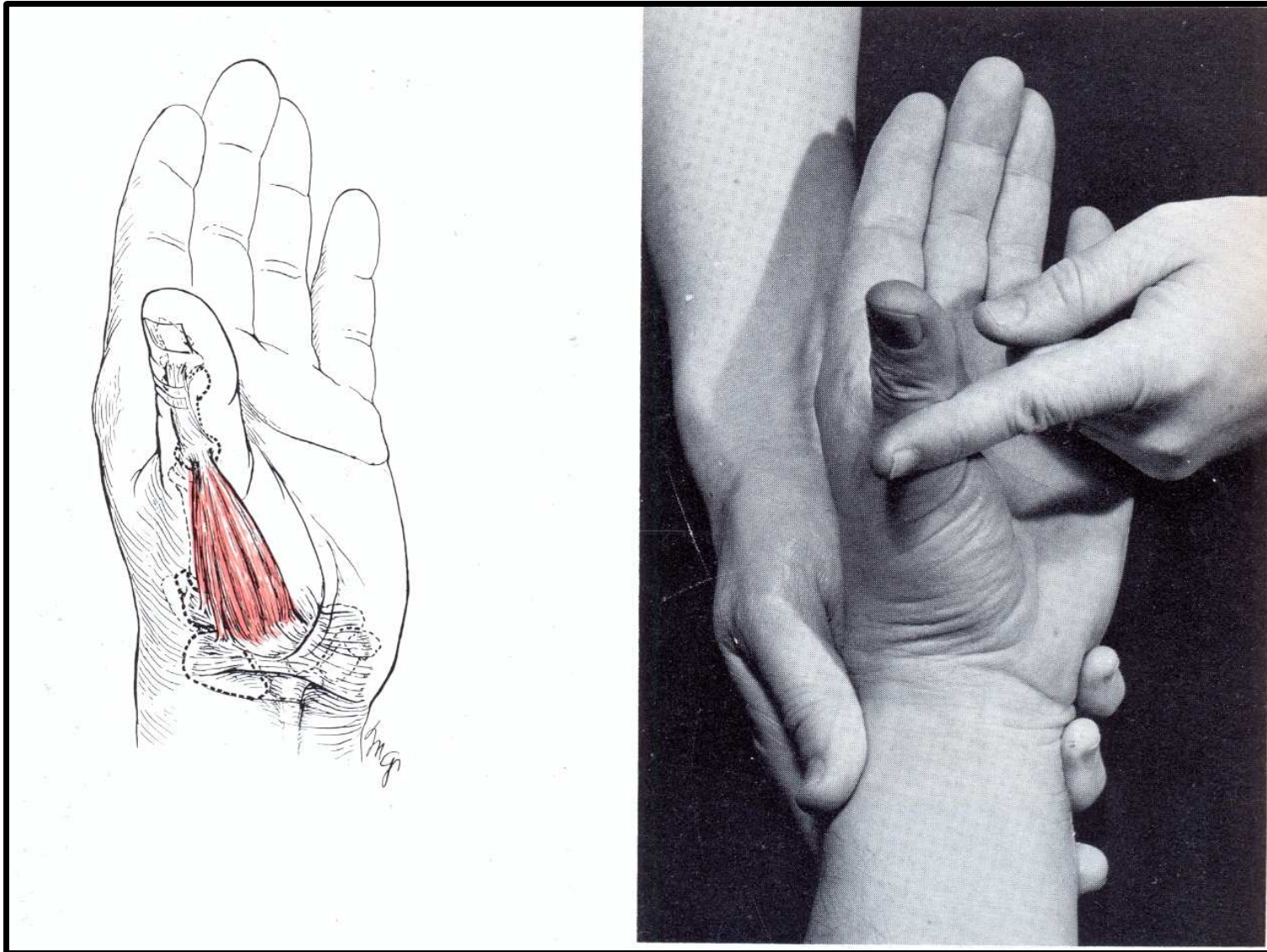

m.flexor pollicis brevis (FPB)



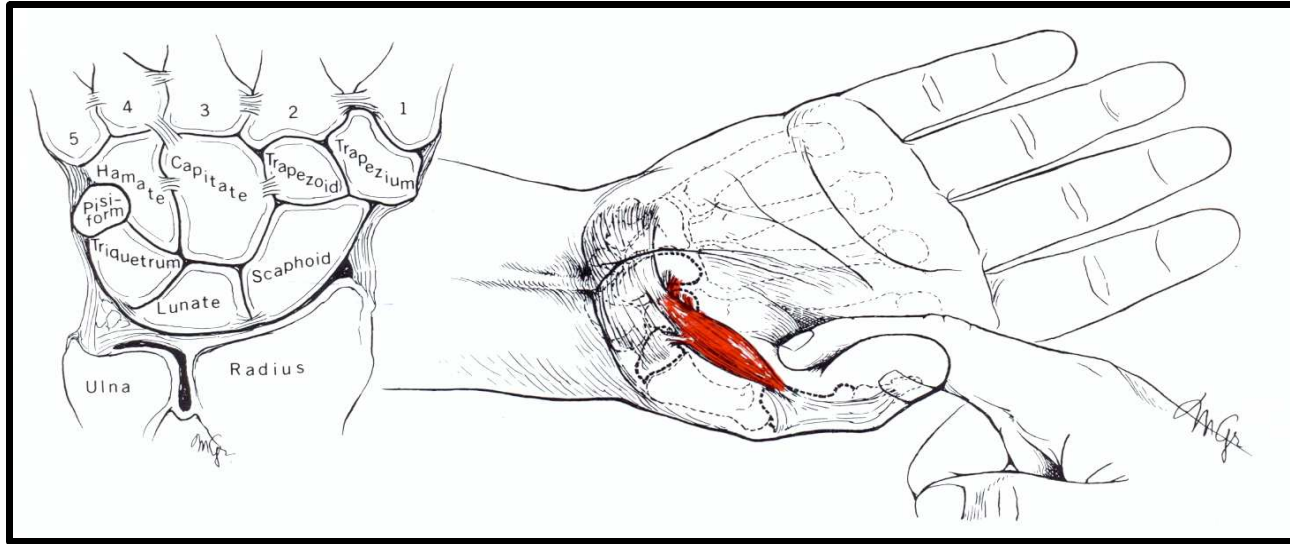

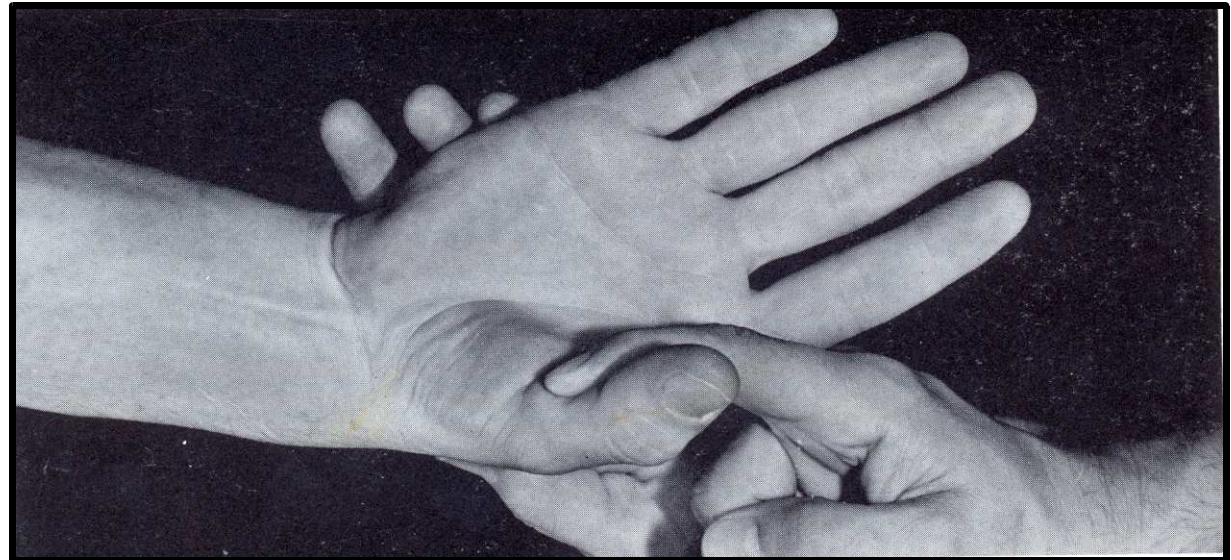

m.opponens pollicis (OP)



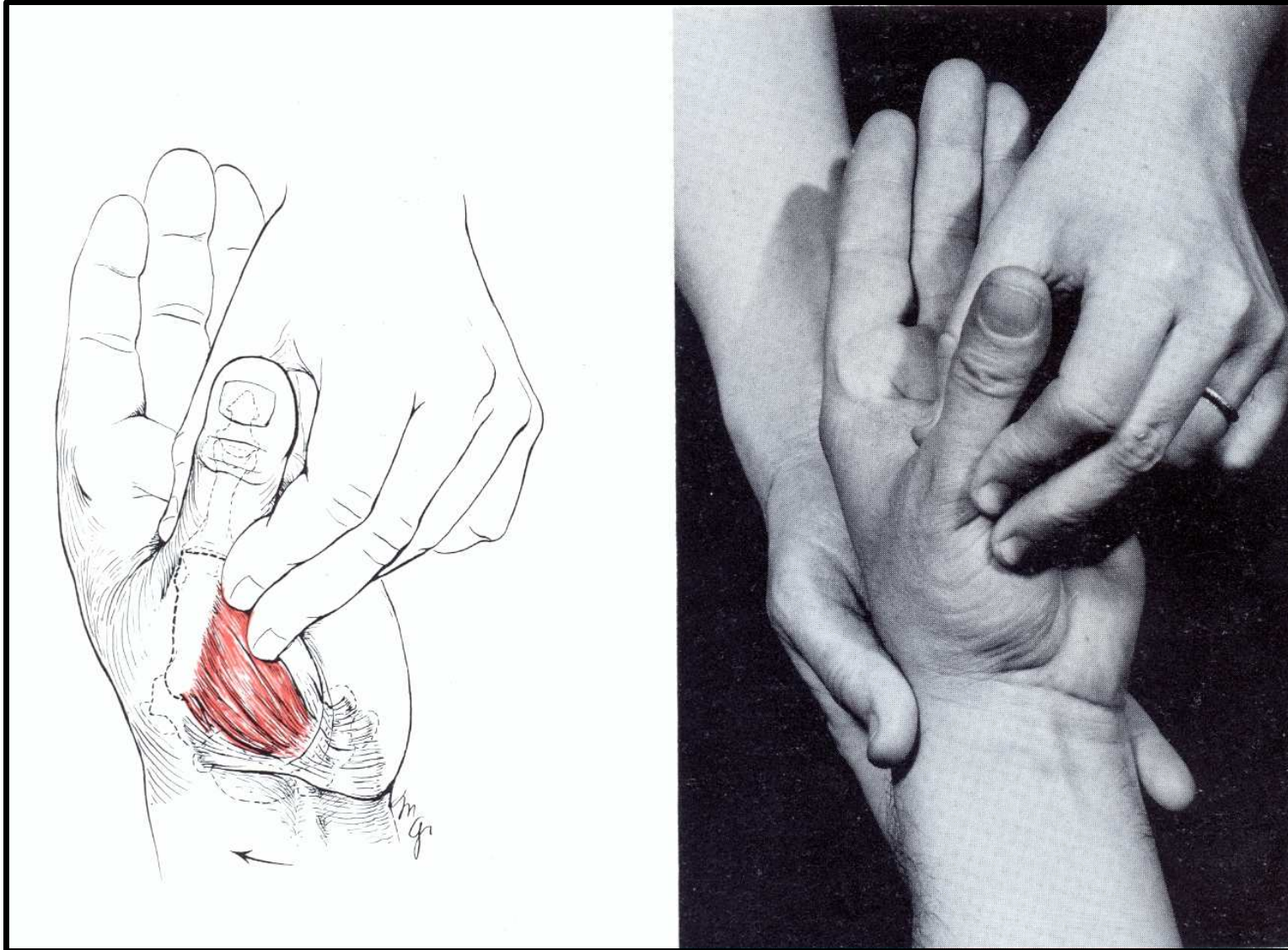

m.adductor pollicis (AddP)

